**A COMPARITIVE STUDY OF  
CAPSULORHEXIS, LINEAR CAPSULOTOMY  
AND CAPSULOPUNCHURE TECHNIQUE  
FOR PLANNED ECCE WITH PC IOL  
IMPLANTATION**

**THESIS**

**FOR**

**MASTER OF SURGERY  
(OPHTHALMOLOGY)**



**BUNDELKHAND UNIVERSITY  
JHANSI (U.P.)**

---

**2000**

**SHEFALI GUPTA**

---

**Dedicated**

**To**

**My Mother Inlaw**



Department of Ophthalmology ,  
M.L.B. Medical College Jhansi (U.P.)

**CERTIFICATE**

This is to certify that the work entitled "**COMPARITIVE STUDY OF CAPSULORHEXIS , LINEAR CAPSULOTOMY & CAPSULOPUNCTURE TECHNIQUE FOR PLANNED ECCE WITH PCIOI IMPLANTATION**"

Which is being submitted by **Dr.Shefali Gupta**, as a thesis for MS(Ophthalmology) examination, was carried out in the Department of Ophthalmology, MLB Medical College Jhansi .

She has put in the neccessary stay in the department as per University regulations .

Dated : 1/3/2000

  
(Dr. B.S. Jain )

M.S. ,

Associate Professor & Head  
Deptarment of Ophthalmology  
M.L.B. Medical College  
Jhansi (U.P.)

Department of Ophthalmology ,  
M.L.B. Medical College Jhansi (U.P.)

**CERTIFICATE**

This is to certify that the work entitled "**A COMPARITIVE STUDY OF CAPSULORHEXIS , LINEAR CAPSULOTOMY & CAPSULOPUNCTURE TECHNIQUE FOR PLANNED ECCE WITH PCIOI IMPLANTATION**"

Which is being submitted by **Dr. Shefali Gupta**, as a thesis for MS(Ophthalmology) examination, was carried out in the Department of Ophthalmology, MLB Medical College Jhansi .

She has put in the neccessary stay in the department as per University regulations .

Dated : 1/3/2000



(Dr. G.D. Gupta )  
M.S. DOMS ,  
Retired Professor & Head  
Deptarment of Ophthalmology  
M.L.B. Medical College, Jhansi (U.P.)  
(Guide)

Department of Ophthalmology ,  
M.L.B. Medical College Jhansi (U.P.)

**CERTIFICATE**

This is to certify that the work entitled "***A COMPARITIVE STUDY OF CAPSULORHEXIS , LINEAR CAPSULOTOMY & CAPSULOPUNCTURE TECHNIQUE FOR PLANNED ECCE WITH PCIOL IMPLANTATION***" Which is being submitted by **Dr. Shefali Gupta**, as a thesis for MS(Ophthalmology) examination, was carried out in the Department of Ophthalmology, MLB Medical College Jhansi .

She has put in the neccessary stay in the department as per University regulations .

Dated : 1/3/2000

  
(**Dr. B.S. Jain**)

**M.S. ,  
Associate Professor & Head,  
Deptarment of Ophthalmology  
M.L.B. Medical College, Jhansi (U.P.)  
( Co - Guide)**

## **ACKNOWLEDGEMENT**

I wish to express my gratitude to all of them who helped me to complete the present work .

I am indebted to my teacher and guide **Dr.G.D.Gupta MS, DOMS Retired Associate Professor & Head of the Department of Ophthalmology MLB Medical College, Jhansi** for giving me the privilege to work under his affectionate guidance. The present work at every stage bears the impression of his valuable suggestions, constructive criticism and meticulous attention . I am extremely grateful for the ceaseless attention he paid to my problems, and constant encouragement throughout his work . He inspired with his precisions in work , untiring zest and unfathomed knowledge throughout this humble venture .

I fail to express my sense of indebtedness from the deepest recess of my heart to my esteemed benevolent feature **Dr.B.S.Jain MS , Associate Professor and Head of the Department of Ophthalmology MLB Medical College, Jhansi** for helping me the way out to my problems during the couse of my study and for teaching me the

fundamentals so that I could continue to learn for the rest of my life.

I would like to acknowledge my indebtedness to **Dr.V.K.Misuriya MS, Associate Professor Department of Ophthalmology MLB Medical College, Jhansi** who helped me the way out to my problems during the course of my study work.

Not to be forgotten the sincere support , dedication and very affectionate behavior of my husband Dr. Vikas Gupta who shared all pains with me.

I pay my humble regards to my father Shri M.G.Gupta and mother Smt. Vimala Devi and my brother Mr.Mukesh Gupta and my bhabhi Mrs. Rajesh Gupta.

I express my sincere thanks to AISECT Computer Centre for computer typing.

Finally , I must my sincerest gratitude to my patients who allowed them selves to be a part of an effort to expand the frontiers of the medical sciences .

1/3/ 2000

*Shefali Gupta*  
**SHEFALI GUPTA**

# CONTENTS

*INTRODUCTION*

*1 - 4*

*AIMS & OBJECTIVES*

*5*

*REVIEW OF LITERATURE*

*6 - 56*

*MATERIAL & METHODS*

*57- 66*

*OBSERVATIONS*

*67- 82*

*DISCUSSION*

*83- 93*

*SUMMARY & CONCLUSION*

*94 - 99*

*BIBLOGRAPHY*

*100- 117*

# INTRODUCTION

## INTRODUCTION

Cataract is one of the most important cause of visual disability in our ageing population . The surgical technique of cataract surgery and visual rehabilitation of the surgery has come long way since ancient times of Indians & Egyptians in form of reclinatioin , depression or couching (Stallard ) or since the 1<sup>st</sup> recorded intra-capsular cataract extraction by Charles Saint Yves in 1772 .

A successfully performed cataract extraction is only the first step in visual rehabilitation of the patient. The traditional method of correcting aphakia by using spectacles has many difficulties i. e. magnification by 30% , reduced peripheral field of vision and severe state of spatial disorientation of the patient .

The most exciting development in the field of cataract surgery in recent past has been the use of intra-ocular lens implant (IOL) , which is free from all the optical problems of the spectacles and physical problems of contact lens .

Harold Ridley was the first to concieve the idea of IOL implant and used it for the first time in 1949 . Ridley (1951 ) correctly postulated that the cataractous human lens would be best replaced by an immobilised artificial one at or near the location of human lens . IOL



implantation initially done along with an extra - capsular cartaract extraction . This further steered the evolutionary surgical procedures & methods to extracapsular methods encouraged by teaching and examples of Kelman (1967) , Pearce (1975) , Shearing (1977) and Rosen (1990) .

It was not untill 1977 when shearing introduced his J loop posterior chambers lens which was essentially a modification of original barraquer anterior chambers lens, the PCL started to enjoy their present day popularity. Various other types and modifications of posterior chambers lenses i.e. C loop modified J loop etc.have been developed. Other types of lens are the anterior chamber, angle fixated, iris supported & iridocapsular implants, of all these posterior chambers lens have been most promising. In the past few years there have several modifications.

Ions in design & techniques of implantation of posterior chambers lens & in the search for a perfect procedure with long term stability. Interpreting consideration have assumed a special importance. There has been considerable debate over whether the loops of posterior chambers lens should be replaced in the cleft formed between the posterior capsule and anterior capsule remnant (In the bag) or slide it between the anterior

capsule remnant and the iris to rest in ciliary sulcus . Argument in favour of "in the bag" placement are related to a concern that the contact with soft ciliary tissue might lead to various complications whereas the capsular bag being a non-viable vascular tissue would minimize these complication . In favour of ciliary sulcus placement is surgical simplicity of placement ,whereas "in the bag" the surgeon is not salvaging the capsular flaps that may interfere with cortical clean-up .

Taking into account all the studies done in the above regard the evidence is in favour of "in the bag" placement as a surgery of choice as regarding less complications in short term and long term post-operative period . Different methods have been described for anterior capsule surgery which is the first step in a successful extra -capsular cataract extraction namely capsulopuncture technique , envelope technique and recently described continuous curvilinear capsulorhexis . Till recently envelop technique was probably the choicest of all for ensuring an "in the bag" placement . Till Gimble in 1984 & Neuhan in 1985 described a method of capsulotomy i.e. the capsulorhexis , this is a greek word where hexis means to tear .

Capsulorhexis through difficult to perform initially , seems to be an ideal way to secure long term capsular fixation & centration of a PC IOL . Assia et al (1991) . An unwelcome consequence of cataract surgery is an alteration in corneal curvature resulting in an astigmatic

REVIEW  
OF  
LITRATURE

## AIMS AND OBJECTIVE

1. To evaluate the peroperative surgical problems during continuous curvilinear capsulorhexis , linear capsulotomy and capsulopuncture technique with planned ECCE with PCIOL such as :-

- ( i ) Creation of capsular flap .
- ( ii ) Nucleus delivery .
- ( iii ) Removal of cortical matter .
- ( iv ) Insertion of PCIOL .
- ( v ) Rupture of posterior capsule etc.

2. To study the intra-ocular lens centration in the posterior chamber with continuous curvilinear capsulorhexis method , linear capsulotomy method and capsulopuncture technique .

3. To evaluate the visual outcome at 3 months follow up and any other significant findings .

## REVIEW OF LITERATURE

### ANATOMY:

**CILIARY SULCUS :** The concept of ciliary sulcus was first mentioned by Shearing (1978) when he described the insertion of IOL. This anatomical site can be described as a recess or depression in the transition of posterior part of the iris into the ciliary body, before the ciliary processes begin. A circumferential groove extends between the posterior surface of the iris root and the ciliary processes which becomes evident upon dissection. This groove is termed as ciliary sulcus Stefni (1985). It could be one of the many potential sites in the space between the iris root anteriorly and the ciliary processes with the zonules posteriorly were a PCL. Can be fixated Hooper (1981).

**CAPSULAR BAG :** It is generally accepted today that the better location of the IOL is in the lens capsular bag Apple D.J. (1984). Equatorially this capsular bag measures approximately 9.6mm and 4.5 mm anteroposteriorly Apple D.J. (1989). The dimension of the bag depends on the volume of its contents. Therefore certain qualities change after ECCE and the new capsular bag dimension increases to 10.5 -10.7 mm Blumenthal (1990). This is due to centrifugal zonule traction and relaxation of equatorial part of capsule Freeman in 1978 gave the concept of "capsular

compliance" indicating that the capsule will stretch to accept a larger lens. The posterior capsule is much thinner ( $3\text{ }\mu\text{m}$  -  $4\text{ }\mu\text{m}$ ) than anterior ( $10$  -  $15\text{ }\mu\text{m}$ ). Asia & Legler have further suggested that if zonules are intact the capsular bag cannot stretch more than 12 mm. Thus it is unnecessary for IOL diameter to be more than 12 mm if secure fixation assured in the bag. Assia & Legler (1991).

**LENS CAPSULE EQUATORIAL ZONE** : The germinal epithelium of crystalline lens is located at the equatorial zone of its capsule. This makes removal under direct vision a physical impossibility and therefore lens fibre generation is always prone to occur even though the surgical procedure is meticulous.

**ZONULES** : The supporting ligamentous apparatus for the crystalline lens is the zonules, an encircling arrangements of fine fibres. Its function is well known in terms of accommodation and support and it is in this latter capacity that may be compromised during cataract surgery as a result of inappropriate capsular surgery. The shape and optimal size of the capsulotomy are related to the zonular junction with anterior capsule Bluementhal (1990). The zonular fibers are attached 1.0-1.5mm to the posterior capsule and 2.0-2.5mm on the anterior capsule. Their direction is perpendicular to the equator and their junction creates a zonular lamella, leaving 6.0mm zonule free area on the anterior capsule. Streeten and Pulaski (1988)



demonstrated that the anterior zonules encroach closer to the center of the anterior lens surface than previously assumed and the central zonule free zone decreases in size with age Farnsworth (1979) .

**SIZE OF IMPLAT :** The common PCLs used at present are of 13.5-14.0mm (Loop to loop) diameter. The leading principle guiding this is to avoid decentration as the location of the loops can not be secured in the bag with certainty during surgery. Blumenthal (1990).

**HISTORY :** The history of cataract surgery can be traced back to ancient times by Indians Egyptians and Greeks in the form of reclinatio, depression or 'couching'. Jaques David pioneered the technique of extra capsular cataract extraction in middle of eighteenth century (David 1753). It was practised with some modifications till early twentieth. Century when the intracapsular surgery became popular . In 1930 this technique was reinforced by use of Alpha chymotrypsin by Barraquer (1958) and cryoextractions by Krawicz (1961) . Charles Kelman (1967) introduced the technique of phacoemulsification using ultrasonic energy, to emulsify the nucleus fragments and aspirated through a small section.

Ridley in 1949-Nov 29 implanted the first modern intraocular lens, a posterior chamber lens. The original idea of an IOL was to have optic centered within the pupillary area behind the iris, in the capsular bag in the vicinity of the original lens. Ridley's implants were big

and heavy and associated complications of glaucoma .Hyphema , Iritis etc.(Ridley 1960).

These disadvantages led to various modifications and nearly 45 years later what has happened in between is an explosion in technological advancements and new methods with new types of surgeries and different types and sites of fixation of IOL implants in the eye ball.

### **POSTERIOR CHAMBER IOLS**

**ADVANTAGE:** The interest in the posterior chamber lens was revived in mid 70s and the first J-Loop Posterior Chamber was Implanted by shearing (1978) .The most important advantages of the posterior Chamber Lenses was Described by Jaffe(1979) as :-

1. It has the greatest separation from the cornea and anterior chamber angle thus reducing the chances of corneal edema ELLINGSON (1977)
2. It permits free mobility of the pupil and adequate mydriasis for Ophthalmoscopic examination .
3. Optical aberrations like image magnification , Lens edge glare , Glitter ,Dazzle , Flutter have been virtually eliminated with posterior chamber Lenses .



4. They demonstrate less Pseudophakodonesis than a prepupillary lens implant .
5. Universal application i.e. even in children where other types of lenses are not very popular .
6. Near ideal position to the natural position of the lens.

#### COMPARITIVE ANALYSIS OF POST OPERATIVE RESULTS WITH DIFFERENT TYPES OF IOLS :-

Posterior chamber IOLS have been shown to give better postoperative visual results as compared to other types of IOLS . Kratz et al (1981) Compared Postoperative results with choyce mark VIII anterior chamber lenses, Binkhorst four loop Iris supported lens , Binkhorst two loop capsule supported lens and the shearing posterior chamber lenses . Although the percentage of patient with 20/40 vision or more was good for all type of lenses , a distinctly larger percentage of patients with posterior chamber IOL (60.8%) had visual acuity of 20/25 or better . In the FDA report on IOLS , STARK and Associates (1983) reported that 88% of patients implanted with posterior chamber IOL had a final visual acuity of 20/40 or more as compared to 80.4% with iris fixated lens , 83.4% with anterior chamber lens and 86.5% with iridocapsular lens implants .

The incidence of various sight threatening complication is lower with posterior chamber IOL implantation. Stark et al (1983) have reported that hyphema, secondary glaucoma, macular edema, pupillary block and late corneal edema developed in higher percentage of anterior chamber and iris fixated lenses than with posterior chamber IOLs. These findings are consistent with those of Kratz et al (1981); these authors have also reported subluxation of IOL to be more common in the iris supported and iridocapsular IOLs than in posterior chamber IOLs. Surgical problems were reported more frequently with anterior chamber IOLs [14% compared to 9% for the other types of IOLs Stark et al (1983)].

### **METHODS OF CAPSULECTOMY**

Anterior capsulotomy is one of the most critical steps in extracapsular cataract extraction. Different types of capsulotomies have been described representative of widely practised methods mainly :

(1) **Envelope capsulotomy** (Liner, Intercapsular) horizontal slot is made which attains removal of lens substance and implantation of IOL as described by Galand A. (1983).

(2) **Capsulopuncture technique** . A punctuate openings smaller in size, joined together to form a large opening.

(3) Continuous curvilinear capsulorhexis as described by Gimble HV and neuhan (1987) independently in which a smooth edged circular opening is made in the anterior capsule which is without any serrations it is made in a tearing manner of a bent cystostome or a Forceps.

The placement of the IOL in the posterior chamber mainly depends on the technique of the capsulotomy used , of all the capsulotomies most commonlly used once are capsulopuncture techniques , which normally lead to placement of the IOL , mainly in the ciliary sulcus , but that also asymetrically .

The ciliary sulcus has been defined by Hoffer (1981) as the potential space between the iris root anterior and the ciliary processes and zonules posteriorly. The major arterial circle which lies in front the circular portion the ciliary muscle (Wolff) is in close relation to this potential space.

Most of the posterior chamber IOL implants after above mentioned capsulotomy methods are placed with at least one haptic in the ciliary sulcus, leading to asymetereial placement. Hansen et al (1988) in their study have found a high incidence of ciliary sulcus placement in eyes after postmortem studies, up to 49% of asymetreial placement and 18% sulcus/sulcus placement.

Similar studies only serve to highlight the fact placing the loops of PCIOL is a blind procedure until they are purposely placed in the capsular bag sheets (1984).

Jaffe has described a method capsulectomy by making a D-shaped anterior capsulectomy by capsulopuncture methods. The credit for developing the endocapsular technique for placing IOL in the capsular bag goes to several individuals from the French speaking part of EUROPE most notably Philippe Surdille and George Baikoff Apple DJ (1989) the easy visibility of the capsular flaps. With this technique makes it easier for the surgeon to place IOL within the capsular bag under direct vision, this method is fairly wide spread now with use of viscoelastic substances to ease it. The added advantage of the method is the ability of the anterior capsular flap to act as a protective shield for the corneal endothelium during various maneuvers of cortical clean up and IOL insertion along with centration, since corneal endothelium does not come in direct contact with any instrument thus the protective effect Galland A. (1983).

**Continuous curvilinear capsulorhexis** which was named after combining the three names given by 3 different surgeons who developed & perfected the technique, continuous tear capsulotomy by H. Gimble, capsulorhexis by Neuhau and circular capsulotomy by Shimizu. Corydon (1991).

The combined term continuous circular capsulorhexis was further modified to continuous curvilinear capsulorhexis by Gimble.H.V. Neuhau .T (1991) (latter to editor) continuous curvilinear capsulorhexis is a smooth edged circular opening in the anterior capsule without serrations , Made by the tearing motion of a Forceps or a blunt cystostome this is becoming very popular because of its capability to reduce the propensity of radial tear formation and subsequent decentration . This further affects surgically induced Astigmatism as induced by the tilting and decentration of the lens .

In this technique the capsular opening being smaller than the diameter of the nucleus the nucleus delivery becomes difficult and the chances of the radial tears in anterior capsule are there theoretically but though rarely seen . Assia et al 1991 have proved in 50 human cadaveric eyes by performing capsulorhexis of various size (2.5mm to 7.5 mm ) and tried delivering the nucleus manually through them , they came to the conclusion that for each 1 mm of capsulotomy the capsule could be stretched for 0.6 mm more , thus the anterior capsule was torn when the circumference was stretched 1.6 times more than original diameter of capsulotomy or 5 times larger than the capsulotomy circumference , Assia et al 1991 have also proved that lens nucleus of profile circumference (sagittal or anteroposterior ) of 18 to 22 mm can be performed through a 5.5 mm opening .



Using a capsulectomy technique that creates a sharp edge or serration on the edge of the anterior capsule will cause a radial tear to occur was proved by Assia et al in an experimental study and the passage of the nucleus through the capsular opening is facilitated through this torn capsule .

A radial tear is defined a tear in the anterior capsule extending from the margin of ant capsulotomy edge radially towards the equator . virtually all these tears Extend till at least 50% of distance of capsulotomy edge towards the equator . Wasserman (1991) A radial tear almost never extends beyond the equator towards the posterior capsule because of the supporting structure of zonules nevertheless the integrity of the capsule is lost .

Budding & Rosen Refuted the Assia et al claims of elasticity of the lens capsule and attributed the stretching of a capsule as simple geometrical mathematical construct(Letter 1991) only to be disapproved by Assia et al where the author proved that the additional opening of the rim is attributed to the intact rim of the anterior capsulotomy which was with out any weak points i.e.Jagged edges which could extend into radial tears Gimble and Neuhau (1990) Together have discribed CCC for the first time and have enumerated various important advantages of this technique over other capsulotomy techniques namely (a)

implantation possible in children over two years of age. Since secure posterior chamber in the bag implants generally cause no problem during physical maturation. Gimble H.V. (1987)

Wasserman and associates (1991) have analysed in 250 operated eyes with IOL at postmortem examination for the presence and number of radial tears in anterior capsule. Over 90% of cases were of capsulopuncture type with 86% of eyes of these showing 1 to 5 radial tears, they further proposed that a more secure in the bag placement was most permanent achievement with only one or less tear in the anterior capsule and that the incidence of these tears was least in a CCC. Thus providing the scientific basis for moving toward and supporting transition toward CCC. They further concluded that C loop IOL was resistant to "pea podding" from the bag with a radial tear than J loop IOL, even if the radial tear did occur and also resist other decentring forces.

In two other separate postmortem studies by Hansen et al (1988) and Brems et al (1986). It was proved that asymmetrical fixation (one loop in the bag and other in the sulcus) is most common cause of decentration while IOL with symmetrical Bag/Bag fixation had an average 0.4mm decentration while IOL sulcus/sulcus fixation 0.6mm decentration and the one with Bag/Bag fixation had 0.8mm average decentration.

implantation possible in children over two years of age. Since secure posterior chamber in the bag implants generally cause no problem during physical maturation. Gimble H.V. (1987)

Wasserman and associates (1991) have analysed in 250 operated eyes with IOL at postmortem examination for the presence and number of radial tears in anterior capsule. Over 90% of cases were of capsulopuncture type with 86% of eyes of these showing 1 to 5 radial tears, they further proposed that a more secure in the bag placement was most permanent achievement with only one or less tear in the anterior capsule and that the incidence of these tears was least in a CCC. Thus providing the scientific basis for moving toward and supporting transition toward CCC. They further concluded that C loop IOL was resistant to "pea podding" from the bag with a radial tear than J loop IOL, even if the radial tear did occur and also resist other decentring forces.

In two other separate postmortem studies by Hansen et al (1988) and Brems et al (1986). It was proved that asymmetrical fixation (one loop in the bag and other in the sulcus) is most common cause of decentration while IOL with symmetrical Bag/Bag fixation had an average 0.4mm decentration while IOL sulcus/sulcus fixation 0.6mm decentration and the one with Bag/Bag fixation had 0.8mm average decentration.



accidental intracapsular delivery risk of zonular rupture of fibres and vitreous loss has been described by Haris .

D.J. (1991) Allamallah O.F.(1989) . All these surgeons were using the conventional method of expressing the nucleus through the small circular opening thus leading to these above mentioned complications .

In another study the elastic property of the capsule was analysed . This study revealed that a capsule will rupture only after the circumference of the stretched opening is 5 times the diameter of capsulotomy , in this study of 6mm the rupture occurred after stretching beyond  $5 \times 6 \text{ mm} = 30 \text{ mm}$  , and largest sagittal or profile circumference of a nucleus i.e. 8.5 mm in diameter and 4 mm in thickness is approximately 20 mm thus well in safety range for capsulorhexis rim to remain intact after nucleus delivery Assia et al (1991) .

Different instruments and techniques have been described by various surgeons to ease the capsulorhexis procedure and to ease delivery of nucleus from the capsule in to the Anterior chamber Corydon L.(1991) devised a surgical canula , Kershner (1989) a single forceps , and also a modified forceps by Corydon L. (1991) , Nishi O. (1990) described removal of nucleus out of the capsular bag by an irrigating capsule retractor, Thim K. et al (1991) described delivering the nucleus by hypro expression in thirty human cadaver eyes and the

capsule rim remained intact without any tear ; Shimizu K. (1988) described a double hook extraction technique by the hydro expression in with BSS Balanced salt solution was more gentle on the capsule & the zonules . Krag et al (1993) found the strength of posterior capsule till point of rupture , i.e. the hydro expression pressure needed for rupture of porteriorior capsule was 59 mm Hg mean SD +/- 10 mm Hg , and also that to express the nucleus the average pressure needed was 13 mm Hg -18 mm Hg with capsulorhexis diameter is 5.5 mm or more . Thim K. et al (1993) disapproved with Krag's finding according to them the pressure needed with hydro expression was 32 mm Hg for a smaller opening than 5.5mm where he advocated using Healon i.e. Viscoexpression to deliver the nucleus and comparitively the capsular bag pressure was lower with Viscoexpression , thus proving Viscoexpression is safer and gentle in such cases for capsulotomies larger 5.5 mm they found that hylroexpression was equally safe but not as gentle .

Maher J.F. (1988) suggested giving relaxing incision in the anterior rim and then lifting the nucleus in the anterior chamber to ease its delivery but " the proceduere defies the whole idea of maintaining the intact anterior rim of capsule " according to ,Blumenthal M. (1990) , "changing the true bag to a false bag " Witteman(1989) suggested a use of larger capsulorhexis for nucleus expression of 7 to 8 mm size again to ease the nucleus delivery but it was found that opening of this

size was encroaching on the zonular insertion region anteriorly , thus it may lead to zonular disruption and associated complication Kozaki et al (1991) have shown that the refractive status of the eye with capsulorhexis and IOL implanted in the bag is relatively very stable and does not cause serious astigmatic error . Simillar studies have been done by Colvard et all (1990) Who mesured the decentration of the IOL in operated patient and found the fixation status stable .

Pande M. (1993) did one of the largest series of 210 eyes of CCC with planned extra capsular extraction . He analysed the complication with respect to incidence over time and concluded by the learning curve that . more complications occured during first few months of starting the procedure and gradually over the time the incidence of complications decresed thus proving that the complications were surgeon related rather than inherent defect of the procedure as technique . Leaming (1986) found that in a survey of various anterior capsulotomy techniques found that there is a clear cut in trend of surgeons doing CCC from 1% of surgeons in 1985 to 29% in 1986 , and proggesive increase in the number of surgeons doing capsulorhexis as the procedure of choice , is proved by Leaming (1992) . Who suggest that continuous tear capsulotomy is the procedure of choice amongst 80% of members of American society of catract and refractive surgery .

## **COMPLICATION OF POSTERIOR CHAMBER LENS (PCL) :**

The PCL implantations are now regarded as the most successful intraocular surgery Jaffe (1986) , still complication do occur and among the most common complication seen are : Apple D.J. (1984) .

1. Lens malposition - decentration and dislocation . and different types of loops fixation problems.
2. Inflammation and its sequelae : corneal decompensation , cystoid macular edema .
3. Opacification of media .
4. Faulty fixation of loops and related problems .
5. Postoperative astigmatism .

## **COMPLICATION OF LENS IMPLANT POSITION**

As younger patients with larger and more mobile pupils receive more IOL implants better centration assumes increased importance since these are the patient whose pupils dilate widely especially in dim illuminates and these are the patients who are still occupationally active Brems et al (1986) have determined ,that various optical components such as positioning holes, optical edges within the pupillary margins may causes visual aberrations most commonly with decentration optics. Clinically decentration is defined as the visibility of the edge of the optic in the undilated pupil. Apple D.J. (1984).



Sunset syndrome refers to the inferior subluxation of IOL so that superior edge of the optic becomes visible in pupillary zone, in a study of thousand eyes. Kratz (1979) reported 0.4 % subluxation but no sunset syndrome." Windshield Wiper Syndrome " occurs when PCIOL is poorly fitted or fixed, in this case the implant moves from side to side and causes diplopia or annoying varying vision. Various studies have concluded that total loop diameter, optic size had no apparent effect in IOL centration in the immediate post operative period whereas the location of the IOL fixation proved to be most significant factor specially in asymmetric fixation decentration was found to be significantly higher by Apple (1984), Brem (1986), Hanson (1986).

Least decentration was seen in B/B fixation on radial tears (i.e. Intact CCC). Regardless of IOL size & style but in anterior capsulotomy with radial tear the Decentration was significantly higher Ledger et al (1992) due to "pea podding" i.e. when even when both the loop are in capsular bag due to a radial tear in the capsule uneven forces act on the IOL and thus may cause a loop to escape in sulcus and result in B/S fixation eventually occur and result in decentration. The decentration degree is proportional to the number of tears in the capsule ledger et al (1992).

Asia et al (1991) in their study have stated that in all types of capsulectomy i.e., liner capsulopuncture

there was 100% tear formation in Ant . capsule after lens delivery where as in capsulorhexis it was 0% with same average nucleus thickness 4 Diameter .

Mainly sugeons also have enumerated following causes of decentration which may be early or late :

1. Escape of a loop initially placed in the capsular sac , either intraoperatively , during rotation manoeuvre or dialling of the IOL of postoperatively because of too large anterior capsulotomy that those not leave enough capsular flap to hold the lens in place ("pea pod effect") or escape of the loop from the one the radial tears in the anterior capsular rim .
2. Pupillary capture
3. Distortion of a loop during insertion - most likely with three piece IOL with polypropylene loop
4. Uneven pressure or traction by proliferating residual lens epithelial cells and their derivatives due to fibrous or myoepithelial metapasia , exacerbated by contracture with irragulers anterior capsulotomy may cause unevern force and cause late decentration .

According to Mazzocco (1987) , chances for later decentration of an implant is more with capsular bag fixation . However, Hansen and his associates (1988)

did not find any statistically significant relation between decentration and duration or style of lens .

Several studies define the numerous advantages of capsule fixation . Johnson S.H. (1984) Apple D.J. et al (1984) particularly in term of avoiding the uveal contact in order to minimize such potential as low grade inflammation or uveitis at or near the loop sites . In the series by McDonnell et al (1987). 120 eyes of autopsy cases , 95% had one both loop in the uveal region . 13% of these cases had iritis . 24% cyclitis , and 44% had demonstrated a granulomatous reaction to the IOL loops other previously documented problems both short long term include posterior iris chaffing(erosion) syndrome with microhyphaema pigmentary dispersion syndrome and possible adverse reaction to the loop biomaterial .

The ciliary body is softer in consistency because of its vascular nature . Intraoperative or postoperative migration or crossing of one or both loops in an uveal fixation IOL in to the ciliary stroma or muscle can occur . Miyake et al (1984,1988) have proved that the long term recovery of B.A.B. is delayed in the sulcus fixation posterior chamber IOL in compared to the "in the bag placement by fluorophotometric method".

## **ADVANTAGES OF IN - THE - BAG PLACEMENT OF IOLS**

The concept of placing an IOL in the capsular bag has more than an aesthetic appeal. When the loops are placed within the capsular bag, they become well encapsulated within the sac. Thus the lens loops are firmly held in position by proliferation of cellular material within the capsular sac (sheets). However Olson (1979) expressed the view that the fact that loops were inserted in ciliary body sulcus with some pressure was an advantage, in that, it gave the lens a firm fixation which does not require further synechiae formation. Several advantages of "in - the - bag" placement of IOL have been described in the literature.

### **1. Centration:**

A common postoperative complication following an extracapsular cataract extraction with posterior chamber IOL implantation is optic decentration (Hansen et al 1988). The site of fixation of loops of the IOL have been shown to have an important bearing on this problem. During intended ciliary sulcus fixation, the insertion of second loop often causes the first loop to become firmly implanted in the ciliary body sulcus thus decentrating the IOL towards the first loops Olson (1979). Asymmetrical fixation of IOL loops has also been shown to be consistently associated with 1 to 2 mm decentration of the optic McDonnell et al (1987). Hansen



et al (1988) have reported a decentration of 0.8 mm or more in 60% of the asymmetrically fixated IOLS .

A study of posterior chamber IOL implantation in the capsular bag in 284 patients by Rochels (1988) has shown excellent centration in 87% cases , minimal displacement (less than 0.4 mm) in 12% cases and gross decentration of IOL within capsular bag was seen in only 1% cases.

## **2. Blood aqueous barrier studies :**

The accumulation of fluorescein in the anterior chamber following systemic administration has been used as a sensitive indicator of the effectiveness of Blood aqueous barrier (cunha,1979) (Sanders 1982). Cataract extraction is associated with a transient disruption of the barrier which soon returns to its normal state as compared to the fellow eye Kraft , (1980) Sanders 1982,1983). Kraft (1980) has shown that 22% more fluorescein appeared in the anterior chamber of operated eyes than in control eyes. Six months after surgery the fluorescein concentration was only (12%) greater in the operated eye. Liesegang (1984) has reported no statistical difference in the Blood- aqueous barrier in patients following extracapsular cataract extraction with IOL implantation as compared to the fellow eye one to two years after surgery . Miyake et al (1984) studied the influence of various IOL fixation sites on the blood-aqueous barrier in 106 eyes using slit

-lamp fluorophotometry They found a more severe disruption of the barrier in eyes with posterior chamber lense fixation in the ciliary sulcus than in those with intracapsular fixation .

### 3. Effects observed on histopathological studies :

Several histopathological studies have been reported on eyes implanted with an IOL fixation in the ciliary sulcus. The sulcus fixated loops show erosion and non-inflammatory migration into the peripheral iris as proved by Olson (1980); loops have been found totally embedded in the ciliary body in 30% eyes by McDonnell et al (1987); these authors also found one haptic having totally eroded through the ciliary body and lying in the supraciliary space. Erosion through ciliary epithelium has also been reported by Irvine (1981) and Bleckmann et al (1985).

The sulcus fixated IOLs , having eroded into the ciliary body come to lie close to the major arterial circle. A focal absence of the arterial circle was found in 11% cases , along with a recent thrombus of major arterial circle adjacent to site of erosion of loop into the ciliary body (McDonnell, 1987) .

These observations have led Olson et al (1980) Irvine (1981) and McDonnell et al (1987) to conclude that erosion of uveal tissue may help stabilize the IOL

put at the expense of greater likelihood of intraocular inflammation and haemorrhage .

Apple and co-workers (1984) observed one case where deep erosion of sulcus fixated J- loop posterior chamber IOL into the ciliary body led to anterior segment ischemia and subsequent development of rubeosis and neovascular glaucoma which eventually required enucleation of eye involved .

#### 4. Posterior capsule opacification (PCO)

An important long term complication of extracapsular cataract extraction with or without IOL implantation , is posterior capsule opacification (obstbaum , 1987) the incidence of which has been found to approach 50% in some series three to five years postoperatively (Sinskey , 1978; Lindstrom , 1980). Pathologic examination indicates that the lens epithelial cells usually responsible for PCO are those attached to anterior capsule Hiles, (1980) McDonnell , (1983) Therefore , a smaller anterior capsulectomy , as with the endocapsular technique , might result in a higher rate of delayed PCO . However Nishi (1986) observed that fewer lens loops were present "in -the - bag" in eyes with PCO than in eyes that did not develop PCO after lens implantation .

A taut capsular bag , best achieved with single piece IOL Design placed 'in-the-bag' resulted in a

lower PCO score Hansen so , (1988) . The experimental work of Manfred and co-workers (1988) with the circular disc IOL placed 'in-the-bag' provides additional evidence that the barrier effect is best achieved with a gentle , taut radial stretch on the capsular sac .

#### **4. OTHER ADVANTAGES :**

Hayasaka and associates (1982) have demonstrated that the activity of the lysosomal enzymes is highest in the ciliary body and lowest in the lens , which suggest that loops inside the capsular may be protected from biological degradation by lysosomal enzymes .

In his study on living postoperative eyes , Miyake (1984) has reported that haptics , when properly placed in the bag were sandwiched firmly in the capsular envelope . Residual lens remnants played a bioadhesive role , both between the two capsules . Thus he has concluded that properly positioned capsular fixation may be safe and firm.

Alpar (1985) has reported that the development of new or the worsening of old diabetic and retinal change , as well as cystoid macular edema , were much less if the IOL was implanted in the capsular bag than if the IOL was fixated in the ciliary sulcus .

## IOL DECENTRATION :

A common postoperative complication following extracapsular cataract extraction with posterior chamber IOL implantation is optic decentration (Hansen et al 1988) .

### CAUSES :

An important cause of decentration of the IOL is assymetrical fixation of loops of the lens as shown by McDonnell et al (1987) and Hansen et al (1988) . Legler et al (1992) studied various factors in intraocular lens decentration i.e. IOL dimension , design , style loop fixation and anterior capsular tears in experimental model of post mortom human eyes .

The posterior chamber of various designes style with loop diameter between 12mm to 14mm and after diameter 5.0mm and 7.0mm with symetrical & asymetrical fixation were studied . The decentration was less with capsulorhexies i.e. bag/bag placement and no radial tear of posterior capsule mean D . 20 +/- 0.05mm , asymetrical bag/sulcus fixation in presence of anterior capsular tear was highest in decentration rate (Mean : 68 + / - 2 . 8mm ) .

Assia et al (pth 1991) . Studied the mechanism of radial tear formation in postmortem eyes with various techniques of capsulotomy and also studied the



mechanism of extension of the radial tears by using modified calipers to exert a tearing force . They proposed that in capsulorhexis technique or similar techniques during the delivery of the nucleus or even during IOL insertion considerable force is exerted on the margin of the capsulotomy "Arrow Heads" pointing radially to the periphery and pressure at the capsulotomy margins often extends these tears this may lead to late escape of the IOL loop out of the bag when the capsule contracts ("pea podding" ) thus resulting in decentration.

In the envelope technique the corneal endothelium is protected but to remove a nucleus 8mm in diameter and 3.5 to 4mm thick in center the tear in the anterior capsule must reach the equator. The anterior capsule is cut and torn after the IOL is implanted however , the capsulotomy margin is fully continuous and smooth

Much stronger forces are needed to create a new tear than to extend the pre-existing one and i.e. capsulorhexis is much less prone to radial tearing than other techniques . When there is a serration or tear the molecules tear at edges . Thus the whole tearing force will become concentrated at a point . Thus a much lesser force is required to exceed the intermolecular forces . The integrity of the margin of the capsulorhexis is maintained as long as the molecules at the outer margin remain intact as a continuous chain proposed by Assia et al (1991) .

Other important causes of optic decentration are proliferation of residual cortex , assymetric shrinkage of capsular bag and perforation of the capsular bag of lens loop (Rochels , 1988) .

Delayed subluxation of an IOL is probably most frequently caused by trauma to the eye (Murphy , 1983).

### **CLINICAL SIGNIFICANCE :**

Undesirable visual complication such as glare , halo monocular diplopia or other visual aberration can result from the presence of posterior chamber lens optic edges , positioning holes or loop optic junction within the pupillary aperture . In a series of 75 autopsy eyes with posterior chamber IOL Brems et al (1986) have observed that in 71.1 of cases on optic edge as on element of optic such as the postioning hole , was selvoled either within pupillary apperture (average pupillary diameter 3.45mm ) or within 0.5mm of pupillary margins this finding was most common (92%in cases with asymeric placement of IOL and less common (50% ) with symetric placement .

### **INFLAMMATION**

Intraocular microsurgery is essentially a trauma to the eye and is associated with a series of change that are related to the surgical trauma. Inflammation is the natural tissue response to it. The severity of tissue



damage and alteration of blood - aqueous - barrier (BAB) are responsible for haziness of the media, capsular opacification, synechia, pupillary change and raised intraocular pressure Apple DJ (1984). Significant increase in inflammatory response occurs with the increase in duration of surgery.

Incidence of early postoperative inflammation range from 0.3 - 3.3% with modern generation IOLS Apple DJ (1984). According to first postoperative year. Any inflammation that affect the anterior segment of the eye lead a transient or permanent breakdown of BAB liesgany (1984). Transient uveities after cataract surgery is therefore, no surprising.

BAB which consist of endothelium of iris blood vessels and nonpigmented ciliary epithelium, is susceptible to surgical trauma. There are basically two methodologies to evaluate the ocular inflammation response, namely by studying the alteration of BAB by fluorophotometry and particle counting using laser flare cell meter. Fergusson and Spalton (1991) have shown that eyes with uncomplicated surgery BAB recovered rapidly during first 6 weeks and by 3 months in most of the patients. According to Sanders (1982) et al. the BAB is reestablished by 3 months after uncomplicated surgery and postoperative subconjunctival and topical steroid. Sawa et al (1984) used an index of BAB function in the early postoperative period (6 days after surgery)

and found that PCL does not increase the breakdown of BAB in comparison to ECCE without any implant.

These result suggests that in normal eyes with uncomplicated surgery, recovery of the BAB in the early postoperative period is not influenced by the either the presence or absence of an implant on its position . The changes in the BAB reflect a normal healing and recovery process in the iris and ciliary body. Miyake et al (1984) found more leakage with sulcus fixation of PCL then those with "in-the-bag" fixation on an average follow up of the year, However, after a longer follow up for three years, there was no difference in the leakage between aphakic eyes and those with in the bag or sulcus implant.these result imply that an advantage of capsular bag to sulcus fixation is the prevention of the uveal chafing or eroding which becomes obvious only on medium to long term followup. Miyake and his co-authors (1988) observed that indomethacin has a beneficial action but has less influence in long term.

Mc Donnels et all in their study in post morterm eyes found,

That the errrosion caused to the ciliary body was related to the site of the implant and the density of the hapties rather than the surgical placement.

## **PSEUDOPHYKIC INFLAMMATION :**

Intraocular lenses are fabricated of various biomaterials which like other biomaterials implant elsewhere in the body may elicit such responses as inflammation and fibrosis.

Most IOL loops are made up of polypropylene (prolene) or polymethylmethacrylate (PMMA). Several authors have found (Gallin 1982) Goble (1987) that prolene can activate complement by alternate pathway. Activate of agent for polymorphonuclear neutrophils (PMN) may result in influx of PMNs into the tissues surrounding the implant . So surgeons feel that prolene loops can increase ocular inflammation. But Apple and co-authors (1984) have not observed any evidence that prolene has direct tissue toxicity more than other polymers . PMMA dose not activate compliment directly (Goble 1987) Instead it acts as a support for an immunoglobulin rich coating that in turn induces chemotaxis.

## **MECHNICAL FACTORS:**

In the earlier years of PCL implantation , when ciliary fixation was the rule polypropylene was the prefrred loop material . Because it was believed to provide a more gentle touch within the ciliary region due to greater flexibility (Apple D J 1984) . When morden PCL prototypes were intoduced in 1977-1982 , only a

few IOLs were manufactured with PMMA loops. Generally it was thought that the more rigid PMMA loops exerted greater pressure into the ciliary body structure causing deeper erosion into uveal stroma . With the increasing trend towards capsular sac implantation loop-polymer memory retention has become desirable because the lens capsule can be returned to its original shape . Lenses with C-loops provide the optimal conformation to the circular shape of the capsular sac . Once the lens is inserted it is advantageous for the loops to exert a gentle pressure along the arc of equatorial margin . Stretching the posterior capsule evenly across the back surface of the IOL optic.

### **TOXIC LENS SYNDROME:**

This term was originally used to denote a sterile postoperative inflammation following IOL implantation and often associated with hypopyon or vitreous reaction (Hunter 1987). Direct ocular toxicity caused by residual polishing agents on IOL surface wet pack

sterilisation or the early drypack sterilisation are some different causes of this syndrome (Meltzer 1980) .

**ANTERIOR SEGMENT ISCHEMIA:** is an uncommon IOL related cause of inflammation . Apple and coauthors reported a case of anterior segment



ischemia that resulted from deep erosion of the lens loop into the iridociliary sulcus with partial bisection of vascular plexus within the ciliary muscle Apple DJ (1984) .

### **BIODEGRADATION:**

Surface fissures or cracks may appear on the loop due to superficial oxidation or change in crystallinity of the outer surface of the polymer . These are superficial and represent no more than 1-2% of loop diameter . This appear to be time related process and approximately takes 2 or more years to occur.

### **UVEAL COMPLICATIONS**

#### **IRIS DISTURBANCES:**

The iris which makes up the most anterior portion of the uveal tract is highly vascularised tissue and prone to inflammation when irritated . It has long been recognised that the more an IOL rubs against iris , the greater is the risk for subsequent inflammation . Iris or erosion chafing leads to BAB breakdown and release of inflammatory mediators (Miyake 1984) . The lens capsular sac is the fixation site that isolate a PCIOL from the uveal tissue (Apple D J 1984) whereas sulcus fixation can cause iris stroma thinning and/or loss of iris pigment epithelium .

"Microhyphema syndrom" or "Visual white out" is another sequelae to iris chafing . Liepman (1982) who coined the term white out syndrom was able to control the bleeding in some eyes by immobilising the iris with miosis or mydriasis . He attributed the bleeding to friction between the lens and vulnerable capillaries at the pupil . Since iris motion tends to decrease with age , microhyphema syndrome would be expected more in younger patients . Recrrtent microhyphema has also been reported by Jonson and associates (1984) .

Pigment dispersion is another complication of iris chafing (Ballan 1982) . Mechanical chafing by component of an IOL against the posterior iris pigment epithelium is attributed as the cause of this psedophakic pigment dispersion syndrome .

### **POSTERIOR SYNECHIA:**

Clinically significant posterior synechia formation between the iris and PCL or iris and anterior capsular flap is much less likely to occur though it has been observed by several author (McEntyre 1985) . In the intercapsular cataract surgery posterior synechia frequently occur between iris and the anterior capsular remnants and characteristically located at 4 and 8 o'clock position as the anterior capsular margin remain everted here (Raines 1989) . In case of sulcus fixation IOLs , posterior synechia occur mainly superiorly due to surgical trauma (Leipman 1982) . Visual outcome,

however remain unaffected but it can cause cosmetically unacceptable pupil and limit pupillary dilatation making posterior segment surgery more difficult.

### **DISTORTED PUPIL:**

PCLs can sometimes cause pupillary distorted like peaking which may occur secondary to direct contact of a loop on iris root causing iris tuck. Other causes of pupillary anomalies may be postoperative inflammation or iris into the wound. Capsular sac fixation may minimise such problems.

Oval deformation of pupil, like that with anterior chamber IOLs occur in 25% cases usually 6 weeks after surgery. This is progressive and may cause glare. Long axis of the IOL is observed to lie along the oval pupil which may indicate the possibility of mechanical stretching as aetiology.

### **PUPILLARY CAPTURE:**

An uncommon complication which was commonly seen with rigid J-Loop which vaulted anteriorly (approximately 2.6%) (Apple D J 1984). With the introduction of 10 degree posterior angulation by Kratz (1981), the incidence has decreased to 1.4%. However, Lavin and Jagger reported 3.1% incidence of pupil capture. They observed that early capture result from mechanical factors and usually preventable whereas the



late capture is of synechial origin (Lavin 1986) , rarely mechanical in nature. It is rare with in the bag implantation .

### **PUPILLARY FIBRIN MEMBRANE:**

High incidence (4.4%) is reported with Japanese population whereas 1% is the incidence seen in western population . They suggested several aetiological factor e.g. dry sterilisation immature cataract with incomplete cortical clean up, systemic hypertension etc. And may have immunological basis , but according to Nishi O (1988) it is basically a foreign body reaction . he postulated proliferation of traumatised epithelial cells at the capsulotomy margin.

### **POSTERIOR CAPSULAR OPACIFICATION (POS):**

PCO is one of the most common complication of current cataract surgery (Apple D J 1984) , the incidence of which is difficult to state with certainty because the literature present a wide range of data often representing the use of particular surgical technique , lens design and method of implantation (Frezotti 1990). Sterling and wood (1986) reported 18.4 to 50% incidence of late onset PCO after ECCE with PCIOL in patients followed up for 3-5 years . Some other authors also reported similar results (Mc Donnell 1983) . The interval between surgery and the appearance of PCO varies widely .

According to Mc Donnell and co-authors (1987) upto 50% of all adults may developed a secondary membrane within 5 years pstoperatively . Wilhelms and Emery (1980) average opacification time of 26 months after surgery with a range from 3 months to 4 years . There is an age related tendancy towards membrane formation with nearly 100% of paediatrics patients developing capsular clouding within two years of surgery and the rate may drop below 10% in patients over 70 years age Frezzotti and Caporossi reported 11.02% incidence rate for modified J loop lenses and 7.35 % with modified C loop lenses in their study that complete cataracts (mature) had significantly lower tendency to produce postoperative capsular opacification than other cataracts type (nuclear , cortical , suncasular) .

The posterior capsule itself does not opacify but merely act as scaffolding for the growth of a secondary opaque memrane following cellular proliferation the primary source being controversial . Mild early postorervative translucence of posterior capsule (PC) may occur due to deposition of fibrin . inflammatory cells and lens epithelial cells . This type of haze is more common with in the bag fixation of an IOL . The most commonest cause of PCO relates to the proliferation and migration of retained lens epithilial cells and its derivatives into the visual axis

(MC Donall 1983 , Willhelmus 1980) . Different process that contribute to PCO are the formation of metaplastic fibrous tissue . The different cells responsible for PCO primarily arise from three source . First , is the anterior subcapsular cuboidal cells which transform onto fibrous cells , being released from contact inhibition by anterior capsulotomy . They proliferate slowly towards the equator and peel off from the capsule to form second type of cells which develop into the equatorial lens bowe and grow along the posterior capsule. Residual cortical fibers from the equatorial lens bowe that become dislodged and float freely within the capsule are the third source of lens material . They undergo pseudofibrous metaplasia with time. According to M C Donnell and co-authors (1983) , PCO occurs due to proliferation of anterior lens epithelium on the PC and proliferation starts from the site of adherence of anterior capsular flap with the P.C. Thus a wide anterior capsulotomy may be helpful to reduce the risk of PCO . However , Apple et al (1984) do not agree . According to them , the origin of PCO are the cells from lens equatorial bowe.

### **CLINICAL TYPE OF PCO**

1. **Haze:** Due to cellular migration . Visual deprivation occurs only when it become multilayered .
2. **Wrinkling:** Due to contraction of myofibroblast like cells .

3. **Elsching ' s Pearls .**

4. **Fibrosis:** Seen as dense white opacification .

### **CLINICAL FEATURES OF PCO**

1. Intrinsic factors related to the capsule:

(a) Proliferation and enlargement of the residual cells of anterior subcapsular epithelium (glass and , elschnig ' s pearl) .

(b) Fibrosis , likely metaplastic .

(c) Fine folds

(d) Mixed

2. Intrinsic form not related to the capsule and the parenchyma:

(a) Remains of Lenticular fibers  
(Sommering ' s ring) .

3. Extrinsic form unrelated to Lens :

a) Pigment dispersion

b) Exudative fibrosis and /or haemorrhage



## **DEVELOPMENT OF PCO :**

It develops in 3 ways (Martin 1990 ) . Firstly , an early fibrous fraction occurs with in first year often as a result of per or post operative complications . Secondly , after first postoperative year , Lens epithelial proliferation may give rise to in growth of Elschnig's pearl . Thirdly , a diffuse fibrosis reaction is observed .

## **FACTORS AFFECTING PCO :**

1. **Anterior capsulotomy :** A large anterior capsulotomy may reduce the risk of PCO (Freman J 1978) . But according to Apple et al (Apple D J 1985) this is not as the migrating epithelial cells originate in the lens bow zone . Continuous circular capsulorhexis by Neuhann may help to reduce PCO (Neuhann 1987) . Gible (1990) proposed reduced incidence of PCO with CCC by the fact " With strong regular opening , the capsule is strong enough to allow extensive vaccuming of Lens epithelial cells and when most there are removed , there is significant reduction of pearl formation and PCO .
2. **Removal of anterior capsule :** Removal of anterior subcapsular epithelial cells by using ultrasound tip (Nishi O 1987) , Scratcher with bullous tip (Murata 1985) and by other methods cytostatic and cytotoxic agents : (Apple D J ) , may revived the concept of careful removal of anterior capsular epithelium by

which the anterior capsule will remain satisfactorily clear .

- 3 . **Tightening of PC** (Petter C D 1990) : Posterior capsule (PC) in case of in-the-bag PCIOL tightens and narrow the space between the back surface of the optic and PC within fibrous tissue causing this tightening originates from metamorphosing residual lens or iris pigment epithelial cells and melanocytes left in the capsular bag. This tightening may play a beneficial role by eliminating PC wrinkles.

### **IOL DESIGN AND PCO:**

Role of PMMA: It is accepted that the presence of IOL in the posterior chamber can significantly reduce the incidence of PCO (Nishi o 1986). Close contact of the optic might inhibit epithelial proliferation ("no space, no cell", as suggested by Santos et al: 1986). But this might also contribute to fibrosis of the PC by inducing metaplastic differentiation of residual epithelium into Myofibroblast.

### **IOL DESIGN:**

Highest PCO score (Hansen S O 1983) was observed with nonangulated planoposterior and lowest with biconvex and posterior convex 10 degree angulated lenses. Tautness of the posterior capsule is also a contributing factor to PCO score. Single piece lenses



had a lower score (Henson S O 1988) because after implantation PMMA loops resumed their original shape and expanded the PC radially. Asymmetrically stretched PC appears to be critical for minimising contact between PC and the optic, regardless of the optic design. In contrast, PCO was more with prolene loops which can be explained by the fact that they do not reexpand sufficiently to provide the taut skirt necessary for maintaining the contact between PC and the IOL optic.

An intact anterior capsular rim i.e. as in CCC will position the IOL more posteriorly because of the resistance that the angulated optics exert. The angulated haptics of one piece PMMA lens tend to push the optic further keeping the posterior capsule taut against IOL surface (Gimble 1990).

### **CORNEAL COMPLICATIONS**

The corneal complications of cataract surgery are primarily related to the damage of the endothelial cell layer causing lower cell counts leading to corneal edema and decompensation (Bourne 1976). Such stress is probably most detrimental in eyes with preexisting corneal diseases and initially low cell counts. The relatively vulnerable posterior surface of corneal endothelium makes it

susceptible to injury during cataract surgery and its recovery to normal function is limited by poor regenerative capacity.

Both qualitatively appearance and quantitative count of endothelial cell are important in determining the post operative outcome (Rao G N 1984) the latter being highly predictive. Corneas with uniform endothelium tend to do well even with a low overall cell count whereas endothelium showing marked variation and abnormality in size and shape ("polymegathism") is much more likely to decompensate post operatively. This view is supported by other authors also (Glasser D B 1985).

Average endothelial cell loss in ECCE with PCO IOL implantation is 11.6%. (Karff M C 1982) which is less than that reported with other types of IOLS, Matsuda (1988) reported a cell loss of 23.5% marked polymegathism and pleomorphism of cell in ACIOL. Intact posterior capsule the incidence of pseudophakic bullus keratopathy with modern PCLS is started to be in the range of 1-2% (Taylor 1983). Some authors observed 16% cell loss with no apparent intraoperative trauma which increased upto 67% with PCLS. Post surgical trauma and or late indirect endothelial damage by inflammation or pre existing endothelial diseases.

Kaufman and Katz (1976) observed that contact between the IOL surface and endothelium often result in adhesion and subsequent stripping of endothelial cells from Descemet's membrane.

Use of intracapsular and similar small incision capsulotomy techniques that confines the dynamic force of cortex removal within an almost intact capsular sac, appear to minimise endothelium damage. Different experimental and clinical studies confirm this hypothesis (Solomon K et al 1988).

Stripping of Descemet's membrane is another intraoperative cause of endothelial cells loss (Drews 1978). Late indirect endothelial damage can only be explained by assuming a direct toxic effect of mediators derived from foci of chronic smoldering inflammation, either clinical or subclinical (Obstbaum 1979). Such inflammation is usually present at the haptic fixation sites in the ciliary region. Inflammatory mediators like prostaglandins are known to be toxic to endothelium. Moreover, oxidative radicals formed by neutrophils and other inflammatory cells may be toxic to the endothelial cells (1984).

### **CORNEAL THICKNESS:**

Functional impairment of the corneal endothelium can be judged from the measurement of corneal thickness (Leite 1990). However, the alteration of

endothelium can be present long before it is manifested by increased corneal thickness and pachymetry is therefore, a useful but relatively insensitive technique.

Specular microscopy and fluorophotometry are better methods for endothelial functional assessment (Leite 1990). After uneventful surgery, the endothelial cell density rapidly decreases along with and increase in corneal thickness within the first month, morphological changes. Subsequently the rate of the cell loss decreases between 3-6 months post operatively the pattern returns to normal (Matsuda 1984). Hence an increased corneal thickness suggest recent cell loss, while a decreased cell density along with an increased mean cell area suggest a past history of endothelium cell loss and corneal thickness has variable reports.

### **CORRELATION OF CORNEAL THICKNESS AND ENDOTHELIAL CELL LOSS**

Abnormalities in endothelial function are correlated with changes in corneal thickness, then one variable and cannot be expected to be an exact measure of the amount of irreparable damage done to the cornea, any cell damage leads to delay in recovery of normal thickness. Cheng et al (1988) have studied the correlation between the endothelial cell loss and corneal thickness in the early post-operative period using a Haag- Stereit pachemeter (Mishima, 1968) and non contact specular microscopy. Cell loss of 30% or more were found to

have significantly greater change in corneal thickness at 48 hour and five days .

Busacca before sutures were employed . The degree of astigmatism was to be reduced if sutures were used (Green holm ) . Floyd (1950) noted that the degree and axis of astigmatism changed rapidly over the first four post operative weeks and more slowly for a further three month . Ittiff (1967) suggested that post-operative astigmatism could be controlled by careful wound apposition and suturing . Jaffe and Clayman (1975) applied the method of vector analysis and rectangular co-ordinates to quantify the true surgically induced astigmatism . In this classic paper they analyzed a variety of suture materials and techniques of incision and closure and their effect on the surgically induced astigmatism .

### **CLINICAL PROBLEMS WITH ASTIGMATISM :**

Astigmatism results in a number of clinical problems for patients even with properly refracted glasses (Terry). Minus lenses make objects appear smaller and plus lenses make objects appear larger. With astigmatism , the patient does not get a uniform minification or magnifications ; instead he gets an elongation in one direction and a shortening in the other. So, the objects may appear tall or squat or tilted. All these aberrations are compounded in elderly patients who undergo a cataract surgery.



## **FACTORS AFFECTING SURGICALLY INDUCED ASTIGMATISM**

Bartholomew (1988) has defined two factors responsible for the surgically induced astigmatism: Wound gape and wound compression. Wound gape occurs in absence of suture, intended or unintended removal of sutures and in conditions leading to delayed wound healing. Wound compression is produced by a combination of tight, non-absorbable sutures and post-operative wound swelling or edema. The degree of corneal change induced by gape or compression is influenced by the size, position and type of incision.

### **1. SIZE OF INCISION**

A small wound does not tend to gape because of the lateral support that it enjoys the intact limbus. In addition there is less tendency to overtighten sutures in a small wound than in a large wound. With larger incision there is greater likelihood of the cornea being distorted from its original shape. In their study on the human cadaver eyes, Flaharty and associates (1989) have reported that large incision group had twice as much astigmatic change as the small incision group.

Reading (1984) has reported a smaller variation in the mean radial of curvature in patient undergoing phacoemulsification though a small incision as compared to patients undergoing intracapsular cataract



extraction by a large incision . he has concluded that with a smaller incision , a single suture and minimal tissue handling , the resultant changes in corneal curvature were reduced .

## 2. PLACEMENT OF THE INCISION

The further incision is from the corneal optical zone , the lesser the surgically induced astigmatism . Flaharty (1988) reports a 7.9 times more astigmatic change with limbal incision than with a scleral flap incision .

## 3. PLACEMENT OF SUTURES

Deep inserted sutures with wider bites cause a greater wound compression and a higher 'with- the- rule' astigmatism in the post-operative period. In their study on 1557 eyes joffe and clayman (1875) found that placing 10-0 monofilament nylon sutures more superficially in a more posteriorly situated incision gave a with-against ratio of 1:1. Moving the incision closer to cornea and placing the sutures more deeply changed this ratio to 4:1.

## 4. TIGHTNESS OF SUTURES

Lighter the sutures, greater the wound compression and consequently a greater suture

induced astigmatism. Flaharty and co-workers (1989) have studied the effect of suture tension on early postoperative corneal astigmatism in human cadaver eyes. The surgically induced astigmatism was calculated using the rectangular coordinate method (Jaffe and Clayman, 1975). The authors defined the principal meridian as the calculated vector of induced astigmatism. It was considered to represent 'with-the-rule' astigmatism if the vector fell between 70 and 110 degrees, against-the-rule astigmatism if the vector was within 20 degrees of the 180 degree meridian and oblique astigmatism if the vector fell anywhere in between. In the tight suture group the astigmatism was with-the-rule 69% times and oblique in 31% cases. The loose suture group produced against the rule astigmatism 44% times, oblique 38% of the times and with-the-rule in only 18% of cases. The high percentage of against the rule astigmatism in the loose suture group has been explained on the basis of wound gaping inherent to this group which leads to flattening in the meridian perpendicular to the incision (Van Rij and Waring 1984).

## ASTIGMATISM IN CATARACT SURGERY

### HISTORICAL ASPECT:

It is generally reported that corneal astigmatism is with-the-rule in young eyes and that there is a shift towards against-the-rule astigmatism with advancing age (Duke Elder) .

Donders (1984) first showed that unwelcome consequence of cataract surgery is an alteration in corneal curvature resulting in surgically induced astigmatism . The true change in the corneal curvature was measured by sequential keratometry in 1932 by Busacca before sutures were employed . The degree of astigmatism was to be reduced if sutures were used (Groenholm) . Eloyd(1950) noted that the degree and axis of astigmatism changed rapidly over the first four months . Illiff(1967) suggested that post-operative astigmatism could be controlled by careful wound apposition and suturing . Jaffe and Clayman (1975) applied the method of vector analysis and rectangular co-ordinates to quantify the true surgically induced astigmatism . In this classic paper they analyzed a variety of suture materials and techniques of incision and closure and their effect on the surgically induced astigmatism .

## **CLINICAL PROBLEMS WITH ASTIGMATISM**

Astigmatism result in a number of clinical problems for patients even with properly refracted glasses(Terrry) . Minus lenses make objects appear smaller and plus lenses make objects appear larger . With astigmatism , the patient does not get a uniform mimification or magnification ; instead he gets an elongation in one direction and a shortening in the other . So , the object may apppear tall or squat or tilted .

# MATERIAL METHOD



## MATERIAL & METHOD

This study was a comparative clinical study of surgical procedures of Capsulorhexis. linear capsulotomy and capsulopuncture technique with planned extracapsular extraction with PCIOL implantation. Of all the patient attending MLB Medical College with Cataract. 60 eyes with Immature Senile Cataract were studied. eyes with good fundus glow after mydriasis were included in study group of capsulorhexis cases. Eyes with hypermature, mature, complicated, pathological cataract or eyes with any other associated pathology i.e. of anterior segment, i.e. uveitis, glaucoma subluxated lens were excluded and similarly any pathology of the post segment, were also excluded i.e. retinal detachments, vireous opacities, maculopathies etc.

**PREOPERATIVE ASSESSMENT** : Included type of cataract, relevant history, examination. All the patients with hypertension or diabetes were controlled before being taken up for surgery.

The study group was being divided into three sub groups.

Group " A " 20 eyes with ( capsulopuncture capsulotomy )

Group " B " 20 eyes with (linear capsulotomy (endocapsular ) technique.

Group " C " 20 eyes with (continuous curvilinear capsulorhexis technique.

All the cases were subjected to posterior chamber IOL implantation.

**VISUAL ACUITY** : Affected and fellow eyes. Unaided and aided power of glasses. Retinoscopy if possible was done.

**ANTERIOR SEGMENT EXAMINATION** : Under diffuse illumination slit lamp biomicroscopic examination was conducted. Any active or latent pathology was looked for.

**POSTERIOR SEGMENT EXAMINATION** : Using the direct and indirect ophthalmoscope whenever possible. Intraocular pressure was measured.

**KERATOMETRY, BIOMETRY AND IOL POWER CALCULATION** : IOL power calculation was done using A-scan Ophthalmic Ultrasound. Corneal curvature was recorded. The "Sanders-Retzlaff-Kraff" (SRK) regression formula was used to calculate the power. Informed written consent was taken from every patient after the procedure had been explained.

**PREOPERATIVE PREPARATION** : After the routine preparation of the eye prior to surgery, the pupil was dilated with the instillation of a drop each of

Homatrapine 2% and 1% cyclopentolate thrice at intervals of 10 minutes, over an hour prior to surgery. Intensive antibiotic drops were also instilled. Flurbiprofen(0.03%) drop as instilled 6 times at an interval of 20 minutes to prevent peroperative miosis.

**LOCAL ANAESTHESIA** : All the surgeries were done under local anaesthesia with 2% Xylocaine containing adrenaline (1 in 1,00,000) unless contraindicated and mixed in injection hyaluronidase (50-20 units/ml) was added to local anaesthetic for better infiltration. Digital pressure was given for ten minutes to achieve hypotomy. In hypertensives no adrenaline was used.

**SURGICAL STEPS** : All the surgeries were performed under coaxial operating microscope. The eye was cleaned and draped. Lid sutures and the superior rectus sutures were passed. A fornix based conjunctival flap was made and haemostasis was achieved by cauterisation. A corneo-scleral groove was made with a sharp razor blade attachment to the blade breaker from 10 to 2 o' Clock and penetrated at 11 o' clock. Methylcellulose (Visilon) was injected to form the anterior chamber.

After this step different procedures were followed for different types of Anterior capsulotomy.

## IN-THE-BAG POSTERIOR CHAMBER IOL IMPLANTATION BY ENVELOP TECHNIQUE :

Using the bent 26 gauge needle a horizontal incision in the anterior capsule was given at the junction of its upper one third and lower two thirds. Thus an opening was made in the capsular bag while still retaining an upper and a lower anterior capsule flap. The corneoscleral section so as to achieves an adequate opening for the delivery of nucleus. The nucleus was delivered by sliding technique by gently pressing on the posterior lip of the corneoscleral section with a lens spatula. A gentle pressure aided the delivery at 6 o' Clock limbus with a lens hook and a slight tightening of the superior rectus suture. The superior rectus suture was released when the nucleus came in between the lips of the corneoscleral incision. Aspiration of the residual lens matter was carried out using a Simcoe two-way cannula, which allows simultaneous infusion and aspiration. The irrigating fluid used was Ringer lacted solution. The rate of flow of irrigating fluid was regulated so as to maintain a well-formed anterior chamber during the cortical aspiration. The cannula was introduced in the anterior chamber in between the anterior and posterior capsular leaves and all loose debris were aspirated first. The equatorial cortex was aspirated starting from 6 o' Clock position of anterior or posterior capsule. After the aspiration of cortical matter was completed, methylcellulose was injected in between the capsular flaps so as to inflate the capsular sac and to



protect the corneal endothelium while IOL insertion. All the intraocular lenses used in this study were of the loop single piece PMMA with 6mm optic diameter with a  $10^\circ$  forward angulation of the loops. The IOL was held with a Kelman-McPherson forceps near the junction of superior loop with optic, keeping the convex surface anteriorly. The inferior loop was passed through the inferior capsulotomy and was seen to pass behind the inferior capsular flap. The superior loop was then held near its tip and pushed along its axis so as to rotate the lens to a transverse position. The flexing of the superior loop was accompanied by a movement of pronation at the wrist, which ensured that the superior loop would pass behind the anterior capsular flaps. The IOL was dialled, if necessary, using a Sinsky hook to bring the loop transversely and to correct the centration of the IOL in the pupil. Two vertical cuts were made in the anterior capsule from the two edges of the horizontal anterior capsulotomy using the capsulectomy scissors. One edges of the horizontal anterior capsulotomy using the capsulectomy scissors. One edges of the anterior capsule flap was held with a Kelman McPherson forceps and the anterior capsule was torn and brought out of the anterior chamber.



## TECHNIQUE OF CAPSULO PUNCTURE

In these cases the anterior capsulectomy was done using the " Capsule puncture " technique. The bent 26 gauge needle was passed across the anterior chamber to the 6 o'clock position series of communicating punctures were made in the anterior capsule to 12 o'clock on the surgeons' left hand side. The needle moved back to 6 o'clock and procedure repeated to the surgeons' right hand. A wide round anterior capsulectomy as thus achieved by connecting the uncut side towards cut side.

After extending the corneoscleral section, the nucleus was delivered in the same way as described earlier. The residual cortical matter was aspirated using 2-way cannula. During the IOL insertion the inferior loop was passed behind the iris + capsule remnants seen inferiorly. The superior loop was held near its convexity cleared the edge of the pupil the lip was then released so that superior loop passed behind the iris capsule remnants the IOL was dialed if necessary and centration corrected.

## TECHNIQUE OF CAPSULORHESIS

The technique used was as described by H.V.Gimble in the modified form. A bent 26 gauge needle was used as a cystostome a single

puncture was made towards the center of the lens capsule and than gradually guided the tear radically towards 3 o' clock periphery then turning the tear in an arc manner and continuing around the center counter clock wise best control of the tear was achieved by gaining a hold at the place were the capsule was tearing. While completing the capsulotomy it was made sure that the two ends of the tear overlap from the outside in towards the center and not from the center towards outside. Then to deliver the capsule after surface cortex aspiration. The fluid dissection was usually maintained to confirm that it has freed the nucleus. Thus global hydrodissection of the nucleus was injected under the anterior capsule at 9 o' clock thus building up pressure inside the capsule behind the nucleus this resulted in lifting the nuclear pole of opposite side out of the bag. The cannula positioned under the nuclear pole, which is out of the bag and rotated using the nucleus to 12 o' clock. Thus bring most of the nucleus out of the bag wasat this stage slight was pressure at 12 o' clock to deliver the nucleus and the cortical matter aspirated mixed injected in the bag. The IOL was inserted in the bag with the inferior haptic going behind the anterior capsular rim the superior thereafter introduced in a dialling, fashion so as to release the sup. Loop behind the capsular rim, the fixation was confirmed by visualising the intact rim of capsule in front of IOL optic. The corneo-scleral section was then closed with 10-0 monofilament nylon using the continuous shoelace suturing technique. The suturing was started from the

right hand side of the incision taking only a scleral bite at this end of the incision radical bites were then taken until the opposite end was reached. The suturing was then reversed and continued to the starting point where the last bite passed through the corneal edge of the incision.

Before these sutures were tightened methyl cellulose was washed from anterior chamber and pupil constricted over the IOL with interchamberal pilocarpine (0.05 %). The sutures were now tightened taking care to produce an even tension in the wound and to prevent gaping of the corneo-scleral section. The suture ends were then tied and the knot buried in the groove of they corneoscleral section.

A subconjunctival injection of 0.5 ml each of gentamicin and dexamethasone was given at the end of the surgery.

**PEROPERATIVE ASSESSMENT** : Involved all complications occurring with their respective management and the rate at which they occurred were noted in a systematic fashion.

**POST OPERATIVE ASSESSMENT** : Post-operatively the patients were given systemic antibiotics: local steroid-antibiotic drops were started from the first post-operative day. The pupil was kept mobile with

Cyclopentolate 1% instilled daily in the operated eye for the first few postoperative days.

Subsequent examinations of the operated eye were carried out on the seventh day, at the end of the three weeks, six weeks and at three months post-operatively and following were note :

Patient complaints

Visual acuity aided and unaided recorded

Slitlamp biomicroscope examination with undilated and dilated pupil to look for signs of inflammation pupillary and iris changes, like Atrophy and tears lens position, posterior capsule status and opacification. Presence and extent of posterior synechia, if any was noted peaking of pupil, pigments if any.

Fundus examination with the direct or indirect ophthalmoscope.

Keratometry

Refraction and note Astigmatism made.

Special investigation if required, e.g., fluorescein angiography.



Any other late complications i.e. opacification of post. Capsule. IOL Decentration. Measurement of decentration and pupillary diameter were done by method described by Colvard. M et all. (1990)

All eyes were dilated with one drop of 1 Tropicamide and one drop of 10% phenylephrine. The eyes were evaluated at the slitlamp and the greatest distance from the IOL edge and the pupillary margin was measured. If the pupil did not dilate beyond the IOL edge in any area, the IOL was considered to have zero decentration. If the pupil dilated beyond the IOL edge but the IOL was equidistant from the pupillary margin all meridians, or if less than 0.25mm were divided into degree of decentration categories in 0.5mm steps, with IOL decentration rounded off and assigned to the nearest 0.5mm category.

The IOL decentration was measured in the following way:

The slitlamp was carefully focussed at the pupillary plane and the slitbeam axis and width was adjusted to match the greatest distance from the IOL edge to the pupillary margin. The patient was then asked to sit back. Without a millimeter rule was brought into sharp focus and measurement was recorded. The same technique was used for measurement of pupillary width. All data was collected and statistically evaluate.



# OBSERVATION

## **OBSERVATION**

A total of 60 patients were divided equally in to 3 groups.

Group A:- 20 patients subjected to capsulopuncture technique of capsulotomy with PC IOL implantation :

Group B :- 20 patients subjected to envelop (endocapsular) technique with PC IOL implantation.

Group C :- 20 patients subjected . CCC with PC IOL implantation.

The mean age of the patients in Group A was 62 to 63 yrs. Group B 63 to 64 Group C 60 to 61 yr.

### **Sex Distribution :**

**Table :- 1**

Group	Male	Female	Total
A	9	11	20
B	11	9	20
C	9	12	20

### Other Systemic Disease:

There were 6 patients with systemic hypertension and 4 patient with Diabetes Mallietus. But their status was controlled poior to taking them up for surgery.

### Preoperative Visual acuity

Table :- 2

Visual acuity (With Beat correition)	Number of cases		
	Group A	GroupB	GroupC
-- > 6/60	7	6	8
-- fc upto 6 mts	7	8	10
-- HM to PL	6	6	1

Patient with > 6/60 21 case (25%). 25 cases with vision upto fc upto 6m (41.5%), and 14 cases (23.5%) with Vision of HM to PC.

### Pre operative Keratometry

The mean preoperative corneal refractive power was calculated in all the 3 groups

Table :- 3

<u>Group</u>	<u>Along the Steeper Meridian (in D)</u>	<u>Along the Flatter Meridian (in D)</u>
A	44.49	43.82
B	44.48	43.84
C	44.55	42.50

Per-operative, Difficulties, Complication:

**Graph A :      Capsulopuncture**

No significant complication or difficulty seen in capsulotomy by capsulopuncture . Most frequently seen observation was anterior capsule tear extension after nucleus delivery in 18/20 (90% cases ). Iris sphincter damage was observed in 2/20 cases. Other salient observation in this group were cortical aspiration related problem 3/20 (15%), pigment release was another common finding 5/20 (20%), 4 cases of peaking of pupil (20%) . Other difficulties seen were reapted IOL insertion 3/20 cases i.e. (15%) Hyphema in two cases (5%). One case of post capsular (5%) was seen without vitreous loss.

### Peroperative Difficulty and complication.

#### Group B - ENVELOPE (ENDOCAPSULAR) TECHNIQUE

This group presented with 1 case (5%) with difficulty in Ant capsulotomy. Major significant finding was anterior capsule tear enlargement after Nuclear extraction 16/20/(80%) cases. Other observation of this group were one case of iris sphincter tears (5%) Difficulty in IOL insertion 3/20 cases (15%), pigment release 2/20 cases (10%) and one case of peaked pupil 5%. 1/20 cases (5%) was with post capsular plaque which would not be removed during surgery 1/20 cases of Hyphema (5%).

### Peroperative Difficulty and complication

#### **Group C Countinous Curvilinear Capsulorhexis (CCC)**

This group presented with significant difficulty during capsulotomy 6/20 cases (30%) with 3/20 cases of uncontrolled anteriorcapsular tear (15%). Major difficulty encountered during nuclear extraction in 8/20 cases (40%) resulting in ant capsule tears enlargement, in 4/20 cases (20%); other observation in this group are -

(i) Difficulty during IOL insertion 2/20 cases (10%)

- (ii) Ant capsular tear during IOL insertion in 1/20 cases (5%)
- (iii) Pigment release 5/20 cases (25%) cases with reapted IOL insertion and centration . one case (5%) of post capsular plaque which could not be removed surgically.

### DIFFICULTY IN CAPSULOTOMY



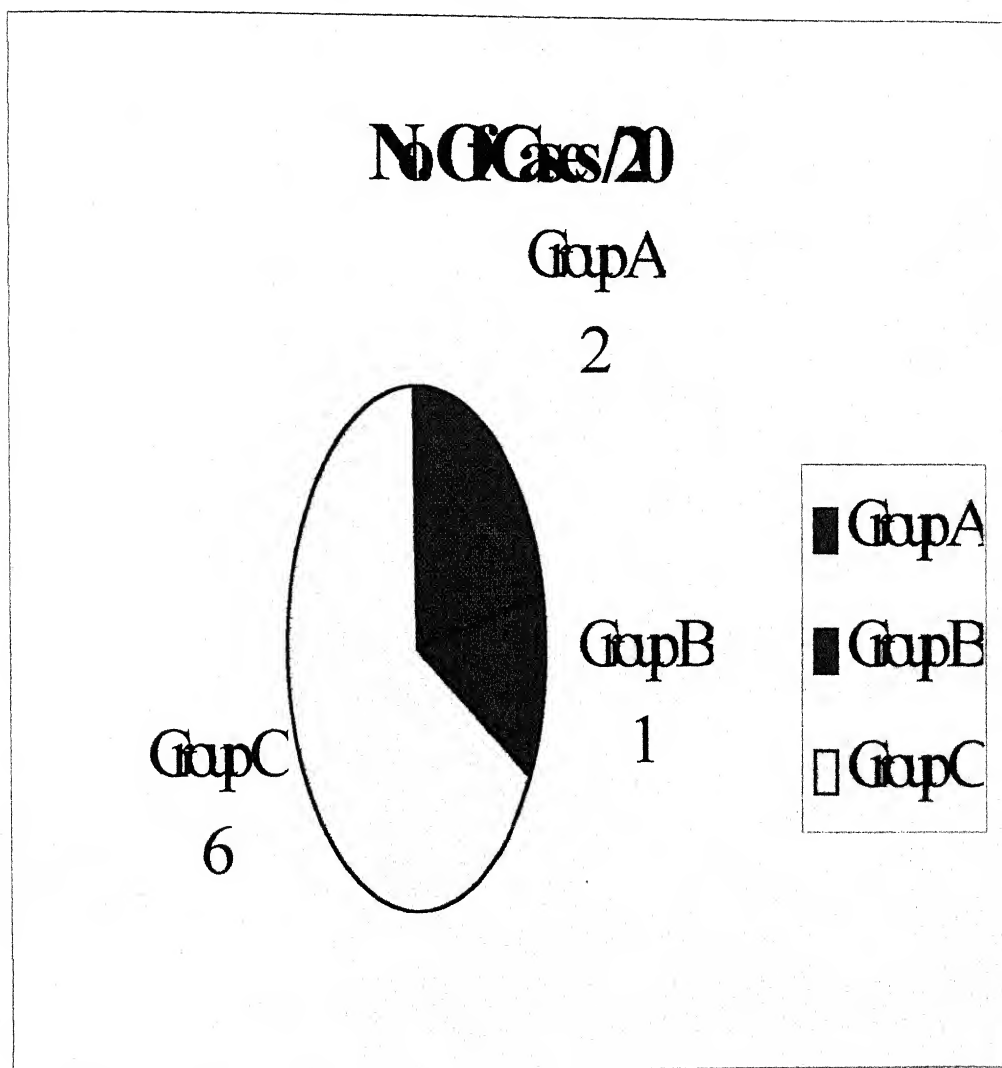

**DIFFICULTY IN CAPSULOTOMY**  
**NO. OF CASES / 20**



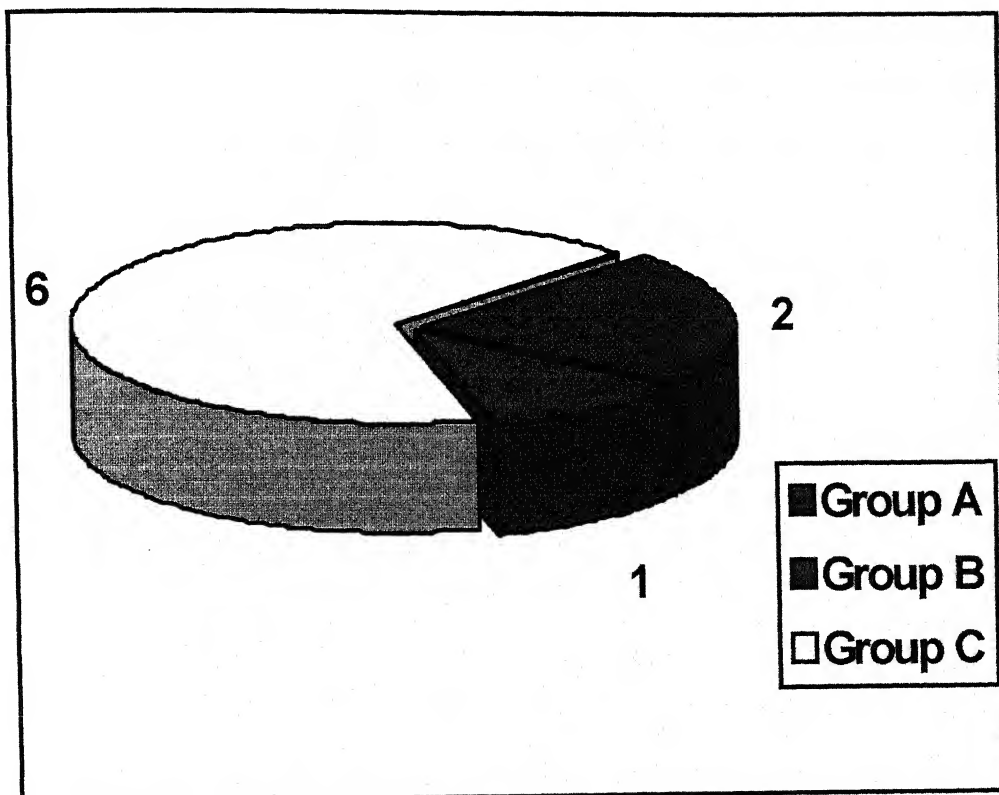

**Table :- 4**

**Peroperative Difficulty & Complications**  
**Technique**

**No cases with Difficult/Complication**

	Group A	Group B	Group C
<b>1. Capsulotomy.</b>			
(a) Difficulty	2(10%)	1(5%)	6(30%)
(b) Torn Ant capsule	nil	nil	3(15%)
<b>2. Neuclear extraction.</b>			
(a) Difficulty	2(10%)	1(5%)	8(40%)
(b) Accident Intracapsular	nil	nil	nil
(c) Anterior capsular			
tear enlargement	18 (19%)	16(80%)	4(20%)
(d) Iris sphincter damage	2(10%)	1(5%)	nil
<b>3. Cortical aspiration.</b>			
(a) Entanglement of			
capsule remanents	3(15%)	nil	nil
(b) Post. capsular rent	1(10%)	nil	nil
(c) Viterous loss	nil	nil	nil
<b>4. IOL Insertion</b>			
(a) Difficult	3(15%)	3(15%)	2(10%)
(b) Stripping of Descemments	nil	nil	nil
(c) Pigment release	5(25%)	2(10%)	5(25%)
(d) Difficulties in centration	4(20%)	2(10%)	1(5%)
(c) Hyphema	1(5%)	1(5%)	nil

## NO. OF CASES WITH CAPSULE TEAR DURING NUCLEUS DELIVERY



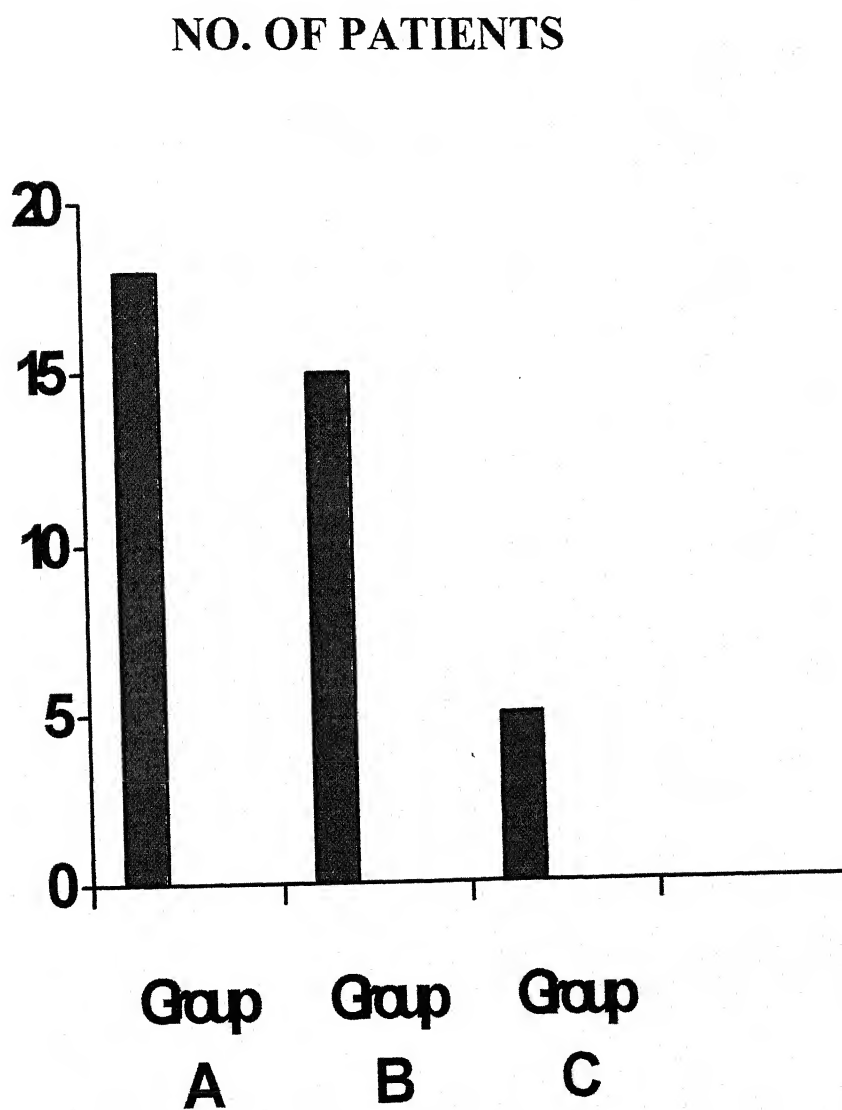

No of Cases / 20

## Post operative complication

### Early post operative complication (less than 4 wks) in 60 cases.

Transient striate keratopathy with corneal oedema occurred in 12 cases out of 60 (20%) wound gape was seen in one patient (1.66%) not associated with wound leak or shallowing of the anterior chamber in the post operative period. Hyphema was seen in 2 cases (3.2%) when cleared up 7 days.

Pigment release was noticable in 7 cases (11.5%) clearing up by 7 day pigment deposit on the lens was seen in 11 cases (17.1 % ) significant iritis seen in 2 cases (3.2%) which persisted till 1 wk and left it sequalae in one of the cases as posterior. Synachiae lens precipitate or lens matter remanents were observed in 3 cases. Peaking of pupil was observed as 5 cases (8.4%)



## Early Post Operative Complications in 60 Cases

Sl No.	Complications	Group A	GroupB	Group C	Total (60)
1	Straite Keratopathy with corneal ocdema	4(20%)	3(15%)	5(25%)	12(20%)
2	Wound gape	0	1 (5%)	0	1 (1.6%)
3	Shallow A/C	0	0	0	0
4	Hyphema	1(5%)	1(5%)	0	2(3.3%)
5	Pigment relase	3(15%)	1(5%)	3(15%)	7(11.5%)
6	Pigment depositon on lens surface	4(20%)	1(5%)	2(10%)	7(11.5%)
7	Lense precipetate or cortical matter	2(10%)	1(5%)	0	3(5%)
8	Peaking of pupil	3(15%)	2(10%)	0	0
9	Iris prolapse	0	0	0	0
10	Iris sphincter tear	2(10%)	0	0	2 (10%)
11	Viterous in A/C	0	0	0	0
12	Endophthalent s	0	0	0	0

## Late post operative complication in total 60 cases

Oval deformation of pupil was seen in 8 cases (13.3%) , 4 of these cases (8.6%) were seen with iris atrophy pupillary capture was seen in 1 case (1.6%). Residual cortical matter was seen in 4 cases(6.6%).

Lenticular precipitates were seen in 4 cases (6.6%)  
 Posterior capsular thickening was seen in 12 cases (20 %) cases but in all cases the opacification was present only mainly in periphery away from visual axis. 2 Cases of capsular plaque , 1 case (1.6%) of cystoid nuclear oedema.

#### Late Post Operative Complications in 60 cases

Sl. No.	Complication	Group A (20)	Group B (20)	Group C (20)	Total (60)
1.	Persistent Corneal Oedema or bullous Keratopathy	0	0	0	0
2.	Posterior Synechiae	2 (10%)	1 (10%)	0	3 (5%)
3.	Filamentary Keratitis	0	0	0	0
4.	Peaked pupil /or Oval Deformation	4 (20%)	3 (15%)	1 (5%)	8 (13%)
5.	Pupillary Capture	1 (5%)	0	0	1 (1.6%)
6.	Iris Atrophy	2 (10%)	1 (5%)	1 (5%)	4 (6.6%)
7.	Residual Cortex	2 (10%)	1 (5%)	1 (5%)	4 (6.6%)
8.	Endothelial Pigmentation	1 (5%)	1 (5%)	0	2 (3.2%)
9.	Lens Precepsitate	2 (10%)	1(5%)	1 (5%)	4 (6.6%)
10.	Post Capsular Thickning	5 (25%)	5(25%)	2(10%)	12
11	Cystoid macular edema	0	1(5%)	0	1(1.6%)
12	RD	0	0	0	0
13	IOL Tilt	1(5%)	1(5%)	0	2(3.2%)

## Pupil Abnormalities

Table :- 5

	Group A	Group B	Group C	Total
(1) Iris atrophy	2	1	1	4
(2) Torn sphincter	2	1	0	3
(3) Iris prolapse	0	0	0	0
(4) Pupil capture	1	0	0	1
(5) Oval deformation	1	2	0	3

## Posterior Synechiae

Table :- 6

	Group A	Group B	Group C	Total 60
Incidence	2(10%)	1(5%)	0	3
Site	4 O' clock 8 O' clock	11 O' clock	0	
Extent	<1	1	0	

## TILT OF IOL

The tilting of the IOL could be appreciated on slit lamp biomicroscopy in 2/60 cases (3.3%) Both the cases showed one haptic in the capsular bag and other haptic in front of the capsular flap (asymmetric placement of the IOL).

Position of the loops of the IOL

A CapsulopunctureGroup.

[Group A]: Both the loops could be seen in front of the capsule remanent 6 cases (30%) but atleast one haptic loop could be seen in all 20 cases in front of the ant capsular remanent. The other loop was not visualised.

B Envelop (endocapsular).

[Group B]: Both the loops of the IOL could be seen in the bags in 7(35%) of cases. One case showed one loop in the bag and other in the region ant. to the capsular remanent, In 12 of the other cases (60%) only one loop could be ascertained to be in the bag wheares other loop could not be visualised.

C Capsularhexis. [Group C]:

12 cases showed 60% in the bag placement of both the loops one case (5%) showed asymtrical placement with one loop out of the bag through the anterior capsular radial tear rest 7 cases (35%) only one loop could be visualised as being placed in the bag. Other loop nor being visualised.

### Post operative visual acuity (12wk)

Corrected post operative visual acuity at 12 wk showed 36 cases (60%) with 6/6 vision, 13 cases (21.6%) with 6/9 vision, 9 cases (15%) with 6/12 Vision. Cases with 6/12 or worse Vision were only 2 in number (3.3%).

### **POST OPERATIVE VISUAL ACUITY (12 WEEKS)**





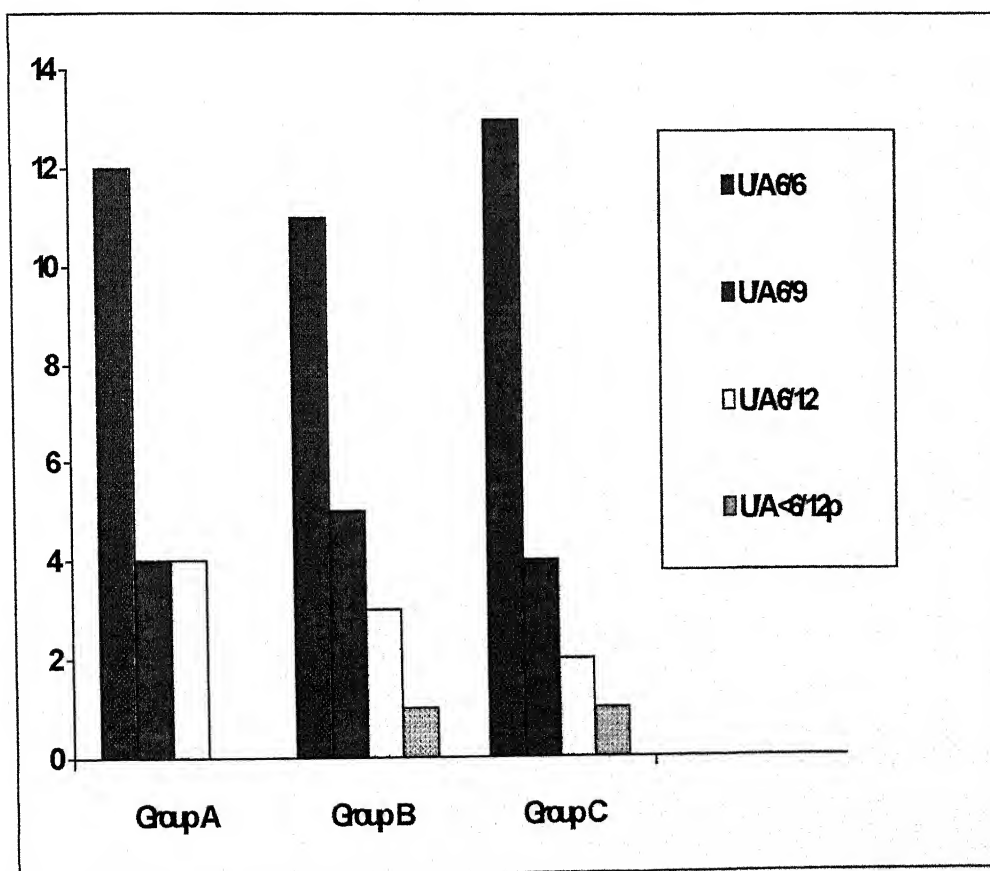

**Table :- 7**

**Post operative visual acuity (12wk)**

Correared U/A	Group A(20)	Group B(20)	Group C (20)	Cases
6/6	12(60%)	11(55%)	13(65%)	36(60%)
6/9	4(20%)	5(25%)	4(20%)	13(21.76%)
6/12	4 (20%)	3(15%)	2(10%)	9(15.5%)
<6/12p	0	1(5%)	1(5%)	2(3.3%)

**Surgical induced Astigmatism**

The corneal astigmatism as found out by keratometry was found to change postoperatively. The surgically induced astigmatism was calculated by using the law of sines and cosines man. All cylinders were transposed to minus form. Details of surgically induced astigmatism in different groups at different time interval are shown in table given below.

**Change of corneal Astigmatism [ Group A]**

**Table :- 8**

	<u>Surgically induced corneal astigmatism</u> (in D)	<u>Range</u>
Preoperative	1.042	0-2.5
2 <sup>nd</sup> day	4.01	1-6.51
6wk	2.30	0.25-5.94
12 wk	1.82	0.25-3.25

### Change of corneal astigmatism [ Group B]

Table :- 9

	<u>Surgically induced</u> <u>corneal astigmatism</u>	<u>Range</u>
Preoperative	1.108	0-2.25
2 <sup>nd</sup> day	4.41 D	1-7.48
6 wk	2.43 D	0.5-4.14
12wk	2.28 D	0.75-3.89

### Change Corneal astigmatism [Group C]

Table :- 10

	<u>Surgically induced</u> <u>corneal astigmatism</u> (in D)	<u>Range</u>
Preoperative	1.02 D	0- 2.5
2 <sup>nd</sup> day	4.12 D	1.26-6.75
6 wk	1.89 D	0.35-4.12
12wk	1.81 D	0.39-4.12

### Astigmatism by Retinoscopy

This astigmatism as determined by retionoscopy at 6 wks was compared with the actual corneal astigmatism at the same time.

Table :- 11

Comparision of Astigmatism As Determined by Refraction, with the corneal astigmation at 6 wks.

Group	Actual corneal astigmatism at 6 wks (in D)	Astigmatism by Retivescopy done at 6 wks(in D)
A	2.13	3.36
B	2.25	2.85
C	1.72	1.30

# DISCUSSION

## DISCUSSION

Visual rehabilitation of an aphakic eye by spectacles causes a considerable limitation of the visual field, spatial disorientation and in unilateral aphakia, results in an intolerable binocular diplopia. Contact lenses can be beneficial to some extent but they carry the problem of fitting and maintenance of proper hygiene during frequent insertion and removal. The dry, hot and dusty environment in our country puts further limitations to the usefulness of contact lenses for aphakic correction. Advanced refractive surgical procedures like keratophakia, keratomelisis (Barraquer 1980) and epikeratophakia (Kaufman 1980) are available only at a limited number of centres and have their own limitations. Keeping in view all these factors the intraocular lens with its optical advantage over other methods of correction, remains the best method for correcting aphakia.

The introduction of IOL implantation by Ridley heralded a new era in the management of aphakia. He chose posterior chamber as the site of implantation of his IOL. However, his implants were associated with iritis, hyphema, glaucoma, lens dislocation (Ridley 1960). These complications with Ridley's original implant led to attempts to place the pseudophakos in the anterior chamber using the angle recess for fixation & iris



supported lenses . Although good initial results were documented following these implants , longer follow up revealed the complication of atrophy and erosion of ocular tissue , corneal decompensation leading to pseudophakic bullous Keratopathy , cellular proliferative reactions, subluxation and dislocation of lens and complications related to loop materials eg. Biodegradation of nylon were seen these lead to numerous modification in the design of IOL . The most notable achievement of the past decade were the replacement of nylon loops by prolene or PMMA and return to post chamber IOL .

**Shearing** original J loop post chamber IOL has undergone a few modification that have resulted in added flexibility and better fixation and centration . The 10 degree angulation of loops has placed the optic of IOL further away from iris and cornea . However the quest for better lens designs materials and technique continues .

In Bag Fixation /s Sulcus Fixation :- The loops of a posterior chamber IOL can be fixation either in the ciliary sulcus or in the capsular bag . Initially the posterior chamber lenses were placed behind the iris , presumptively in the ciliary sulcus with good clinical results . Hoffer (1981) said that the site of fixation of the posterior chamber IOL loops was only of theoretical interest and the final post operative results were equally good with both the fixation site .

However , recent studies have been conducted which show the adverse effect of sulcus fixation on the blood aqueous barriers ( Miyake et al 1984 ) post mortem histopathological studies ( Oslen 1980 , Apple et al 1984 , Mc , Donnell 1987 ) have also supported the fixation of IOL loops in capsular bag .There has been a suggestion that “ in the bag “ fixation lead to better contraction and delays posterior capsular opacification ( nishi 1986 , Hansen 1988 ) .

An attempted sulcus fixation frequently leads to an asymmetrical placement of loops (Hansen et al 1988 , MC Donnell et al 1987 , Miyake 1984 ) which is responsible for IOL decentration and tilt (MC Donnell et al . 1987 , Hansen et al 1988 ). The IOL tilt has been shown to give rise to astigmatism ( Jalies , 1978 ) and IOL decentration may give rise to subjective visual complaints ( Brens et al 1986 ) .

Amongst the method of in the bag placement of the IOL CCC is a new technique developed by Gimble HV ,Neuhau (1990) . This method of anterior capsulotomy is said to assure a 100% confirmed in the bag placement this assure all the benefits of in the bag placement which might not be guaranteed in envelope technique .

Assia et al . in a comparative study of various capsulotomy technique have found a 100% tear formation in the anterior capsule during nucleus delivery

in all other techniques of capsulotomies except capsulorhexis technique showed 0% tear formation .

In present study we have compared the postoperative visual results , complication and astigmatism in patient with in the bag posterior . chamber IOL and ciliary sulcus fixated IOL . In addition we have attempted to established the fact of superiority of CCC over other methods of capsulotomy with planned ECCE along with above observations .

The Design of the Study :- It was a prospective study of randomly distributed 20 cases each of post chamber IOL with fixation in capsulopuncture and in the bag by endocapsular and CCC technique .

#### Methodology:-

Surgical techniques :- Simple capsulopuncture which is widely practised all over was used . The technique we use for CCC is a modified technique described by Gimble H.V. (1990) and technique used for nucleus delivery as described by Paudey A.M. (1993) the advantage of capsulorhexis is a technique in its own right are namely -

- I) Assured used in the bag placement
- II) Reduced incidence of PCO
- III) Facilitation of endolenticular Phacoemulcification
- IV) No interference with lom edges of anterior capsule during aspiration . ( Gimble H.V. 1990) . We

have used . The endocapsular technique of extra capsular cataract extraction for implantation of the IOL with in the capsular bag in Group B . The biggest advantage of this technique is that it enables cortical aspiration with out sacrificing the anterior capsular flaps. Therefor , at time of IOL insertion the loops can be a correctelly passed between the anterior and posterior capsular leaves and capsular bag fixation could be ensured is almost all the cases. Hansen et al ( 1988 ) have also shown complete capsular fixation of all the IOL s implanted by this technique .

We used the posterior limbal bevelled incision for entering the anterior chamber this is based on the fact that an incision further away from the optical zone of the cornea reduces the post operatively astigmatism (Jaffe) .

## INFERENCES

AGE & SEX : We observed no significant difference in the mean age and sex distribution in the three groups , however the mean age of about 58 to 61 years in the 3 group is due to the fact that cataract occures at a relatively younger age in Indian then in the caucasian population as in suggested in the Framenghan eye study ( Kini et al ) .

Pre operative Visual Acquity :- A preoperative visual acuity of 6/60 or more was present in 21 cases (35%) . Visual acquity of finger counting up to 6m was present

in 25 cases ( 41.5 %) and it was reduced to the level of HM or PL only in 7 cases (23.5%) .

Corneal Astigmatism :- The mean preoperative corneal astigmatism was determined by keratometry , 3 of the eyes in this study had no preoperative astigmatism with the rule and against the rule astigmatism was seen in 28 eyes each .

Intraoperative Complication :- An important problem during surgery was presence of posterior subcapsular paques which could not be removed at the time of surgery (15.5%) in one of the case a dense posterior sub capsular plaque in the visual axis did not allow the final postoperative visual acuity to improve beyond 6/12 .

An inadvertent rent in the posterior capsular of occurred in one of our cases (5%) belonging to group A Pearce (1979 ) has reported a 6.8% incidence of inadvertent poaterior capular rent in 444 cases of senile cataract while Maumence and Spark et al (1984) have reported a rate of 14% in 1041 adult eye .There was no incidence of viterous loss in our case . Acheson et al (1988) have reported have incidence of 2% in 100 eyes.

Intra operative sphiucter tear occurred in 3 of our cases 2 in group A and 1 in group B same damage to the sphincter mechanism resulting is minimal pupillary shape in 6 other cases (13.3%) . There the damage to the sphincter mechanism probably occurred at the time of



nucleus delivery because of a rigid pupil or at the time of aspiration in diabetics cases . Where pupillary dilatation was not adequate .

#### Postoperative Complications:-

1. Straite keratopathy with Corneal Edema :- In 12 of our cases 20% we observed a transient strait keratopathy with corneal edema of these 12 cases 4 were seen in group A , 5 cases in group C and only one case in group B . We did not have any case of persistent corneal edema or pseudophakic Bullous Keratopathy , Stark et al (1983) have reported a 0.6% incidence of persistent corneal edema . The incidence of pseudophakic bullous keratopathy have been reported to be in a range of 1-2 % ( Stark et al 1983 , Drews ,1978 ) the decreased incidence in group B was probably due to protective effect of ant capsular flaps to the corneal endothelium ( Galaud A. 1983 )

2. Pupillary Block Glucoma :- We observed no case of pupillary block Glucoma .

3. Wound Gape :- A Slight wound gape occurred in one of our case (1.6 %) belonged to Group B but this was not significant enough to cause any wound leak , shallowing of ant. Chamber , distortion of the pupil it probably occurred because the sutures were left a little loose in an effort to reduce the postoperative with the rule corneal astigmatism .

4. Iris Atrophy :- It was seen in 6 cases (13.3 % ) the incidence of iris atrophy , in a series is higher Group C capsulorhexis 13.3 this is because of the greater contact and rubbing of anterior iris surface during increased intraocular manipulations while doing capsulorhexis the atrophy in these cases was typically seen at or near the site of entry of the capsulotomy needle 10 % cases of group A showed iris atrophy probably due to rubbing of post surface or ciliary sulcus fixated post. Chamber lens . We observed post. Synechia in 3 cases ( 5%) in our series .

5. Cystoid Macular Edema :- Resulting in diminution of visual acuity to 6/24 occurred in one case with capsular bag fixated posterior chamber IOL in group B 16 weeks postoperatively .

6. Late Postoperative Hyphema :- There was no case of late postoperative Hyphema or endophthalmitis in our series . Incidence of late postoperative hyphema has been reported 0.3 % (Stark et al 1983 ) and 1 % ( Kratz et al ) with PC IOL .

7. Post Capsular Opacification and retinal detachment :- Our period of observation is too small for a meaningful discussion on postoperative opacification of posterior capsule opacification and retinal detachment , We observed all post.capsulae thickening in 12 cases (20%) but it was present in the periphery, away from the visual axis in 11 cases and in 1 case it was associated with a

denece posterior subcapsular plaque which could not be removed surgically . we did not see any case with postoperative posterior capsular opacification in the visual axis nor did we see any case of RD in the short follow up period posterior capsular opacification has been reported upto 50% of patients after three to five years of ECCE (Nishi, 1986, MC Donnell et al , 1983, Siusky 1978, Lind storm, 1980)

Retinal Detachment has been reported in .55% to 1.65% of eyes following ECCE with IOL implantation (Binkhorsh 1976, Srider 1977 )

#### Final post operative VA :

A final post operative VA of 6/9 or better was seen in 81.7% of all the cases who under went IOL implantaion 1/20 cases in Group B implantation (5%) had a final post operative VA of 6/24 due to development of CME . 1/20 cases to Group C IOL (5%) had final post operative VA of 6/24 because of a posterior subcapsular plaque in Visual axis

Our results compre favourably with reported in literature Kratz et al 1981 have reported final VA of 6/12 or better in 91% cases Stark et al (1983) reported a final VA of 6/12 or better in 88% of cases with PC IOL .

### Post operative astigmatism :

After cataract extraction with IOL implantation the post operative astigmatism has 2 component the surgically induced Corneal astigmatism and astigmatism due to IOL

In this study we have attempted to find out the difference between to corneal astigmatism and the total astigmatism determined by retinoscopy . The discrepancy between the two would give a estimate of the IOL induced astigmatism .

#### Surgically induced corneal astigmatism :

Can be determined by calculating the difference between preoperative and post operative astigmatism .

Our obseravtion that the surgically induced astigmatism fall rapidly from 2nd post operative day to the sixth post operative week and there after the fall is very gradual upto 12 weeks . Corraaborates with the observation by Cravy (1989) .

There was no significant difference in the surgically induced corneal astigmatism in any of the three groups.

### Astigmatism by Retinoscopy:

The distinction between astigmatism by retinoscopy and that determined by keratometry becomes especially important in higher degrees of astigmatism found after cataract surgery with or without IOL implantation (Taffe) In an Aphakic eye the spherical equivalent of the refractive error is a strong 'plus' sphere the effectivity of which increases with the vertex distance of spectacles the higher the vertex distance greater the effectivity of the lens and smaller the cylinder required so in the eye with a high plus spherical equivalent the cylinder required in spectacles is of lower power than what is suggested by the keratometry on the other end in a pseudophakic eye we tend to overcorrect the patient to make him a low myopia . So the spectacle cylinder will be higher than what is suggested by the keratometry.

We then found the mean discrepancy (between corneal astigmatism and total astigmatism ) to be the most significantly increased in Group A Capsulotomy Group A.

We have also observed a significantly great shift in cylindrical error towards a higher value all retinoscopy in group A ( Sulcus fixated ) then the shift in group B and group C .



# SUMMERY AND CONCLUSION

## SUMMARY AND CONCLUSIONS

1. The study was carried out on 60 patients of cataract 40 years of age or more to compare the results, complications induced astigmatism with intraocular lens implantation in case of different techniques of capsulotomy capsulopuncture, endocapsulorhexis.
2. Patients were divided in three groups A B and C.
3. Visual acuity ; keratometry, retinoscopy, and biomicroscopy eye were done preoperatively and on first third postoperative day and at the end of 3rd week, 6th week and 12 week. In the postoperative period IOL centration and tilt were assessed.
4. A modified T- C loop single piece 6.5 mm PMMA posterior lens was used in the study after an extracapsular cataract extraction, endocapsular technique in group B and CCC was performed in group C, suturing was carried out by 10-0 monofilament shoe lace continuous suturing.
5. Intraoperative complications were posterior capsular rent in 1 case in group A and a sphincteric tear in 3 case, 2 in group A and 1 in group B.

Most notable observation was difficulty in capsulotomy in group C (Capsulorhexies) which presented as uncontrolled tear extension during capsulotomy, this incidence found to reduce in frequency over the period of time as the surgical efficiency improved with experience. Thus proving that the difficulty was experience related, whereas the delivery of the nucleus presented with problems during most of the duration of the study till ultimately the capsulotomy size being made was enlarge to 6 to 7 mm.

6. Early postoperative complications seen were : transient striate keratopathy Group A-4 case (15%) and group C-5 case (25%); minimal woundgape, 1 case in group B (5%).

7. Late postoperative complication seen were : iris atrophy 2 cases in group A (10%) one case in group B (5%) one case in group C (5%) the severity of atrophy was more cystoid macular edema , (1 case in group B (5%) and one in groups A and C; posterior synechiae (2 cases in groups A (10%) and 1 case in group B (5%).

8. Postoperative visual acuity of 6/9 or better was achieved in 16 cases in group A (80%) 16 cases in group B (80%), 17 cases in group C (85%). One case in each in Group A and C had a visual acuity of 6/12 because of a posterior subcapsular plaque and 2 cases in group A due to diabetic maculopathy, 1 patient from group B deteriorated from a vision of 6/6 to 6/24 after developing

cystoid macular edema. Other patients in group A B & C 2,1 and one respectively had developed mild to moderate PCO who later improve to 6/9 or better after yag laser capsulotomy.

9. In the group A where capsulopuncture had been carried out, both the loops could be seen in front of the capsule remnants in 6 cases (30%) rest 14 were seen to have atleast 1 loop in front of the capsule remnants the other loop not being visible, in group B 7 cases had symmetrical fixation of in the bag and in the rest 13 cases only one loop was in the capsular bag other loop not being visualised, in group C 12 cases the position of both loops could be seen in the bag, one case with asymmetrical placement 7 cases where in only one could be visualised in the bag the other not being seen.

10. A decentration of 0.5 mm or more was seen in 8 cases (40%) in group A and 6 cases (30%) in group B and 4 cases in group C 20% of these a decentration of 1mm or more was seen only in 2 cases (10%) in each group A and B 1 case in group C.

11. An appreciable IOL tilt was seen in two cases on slit lamp biomicroscopy one case belonging to each group A & B. Both these cases showed an asymmetrical fixation of the IOL. And no such finding was there in group C.

12. Immediate postoperative (day 2 ) all cases had with the rule astigmatism which showed a rapid decay till 6 weeks and a more gradual decay till 12 weeks.

13. The mean discrepancy between the corneal astigmatism and astigmatism by retinoscopy is maximum with the sulcus fixation IOLs i.e. group A. The discrepancy was observed to be significantly higher than in the capsular bag fixated IOLs of group C.

14. There was no significant difference in pre and postoperative complications in the three groups.

15. Pseudophakic astigmatism is more significant in the capsulopuncture (Group A) than in capsular bag fixation groups. This may be explained by the observation that the decentration of the lens was more common in sulcus fixation (Group A) and may have been associated with greater tilting of the IOL.



## CONCLUSION

Amongst all the three techniques i.e.

- (A) Capsulopuncture
- (B) Endocapsular
- (C) Capsulorhexis

It was felt that Capsulorhexis is good technique can be utilised only when it is followed by phacoemulcification, otherwise it presents with significant difficulty during nuclear extraction as seen in our study. Since in our country the size of the nucleus is larger and the nucleus being hard with sharp edges compared to western counterpart thus leading to radial tears during nucleus extraction.

The advantage of offered by in the bag placement of IOL can not be assured unless the surgery is carried out on a fairly immature cataract.

Amongst capsulopuncture group (A) and endocapsular group (B), the visual result are nearly the same. Though the decentration is more common in group (A) as compared to other groups. And the mean discrepancy between the astigmatism by retinoscopy and corneal astigmatism is also significantly high when group A and C are compared, thus denoting that an IOL induced astigmatism is more in group A, but overall

there is no ultimate advantage as seen in our short span of study as far as clinical outcome is seen and capsulopuncture (group A ) scores over other two methods when it comes to simplicity of the surgery.

# BIBLIOGRAPHY

## BIBLIOGRAPHY

- Apple DJ, Tetz MR, Handen so, al. Intercapsular implantation of various posterior chamber IOLs: animal test result ophthalmic pract. 1987; 5 : (100-134).

- Apple DJ, Mamalis N, Laft Gield K er al, complications of intraocular lenes. A historical and histopathological review surv ophthalmol 1984 ; 29 : (1-54 ).

- Apple DJ, Park SB, Merkely R H , et al posterior chamber intraocular lenses in al series of 75 autopsy eyes part I : loop location. J cataract Refract. Surg . 1986; 12: (358-362).

- Apple Dj , Assia El, wasserman D et al Evidence in support of the continuous tear anterior capsulotomy (capsulorhexis technique ) in: Cargelos Gc, ed, Advances in cataract surgery ; New orleans Academy of ophthalmology. Thorofare Nj slack Inc. 1991: (21-47).

- Apple D. J, Rosen E, Galand A, "safep" cataract surgery through intercapsular technique. Implants in ophthalmology 1989 : 3/1 (18-21).

- Apple DJ. tasa Jc, castaneda Ve, et al posterior chamber intraocular lens (PC IOL) : A clinical goal with bifocal and multifocal IOL In : Maxurell Wa Mordan Lt, eds, current concepts of muthfocal intraocular lens. Therefore , NJS lack Inc, K 1991, 219-231.

- Assia, El , Apple D.J, Tsai J.C, and morgan, R.C : mechanism of radial tear formation and extension after anterior capsulotomy ophthalmology.

- Argento C, Nunez E, waiszgteen R. Incidence of postoperative capsular opacification with types of senile cataracts. J Cataract Refract surg. - 1992-18-(586-588).

- Armstrong T.A - Refractive, effects of capsular bag lens placement with capsulorhexis techniques- J cataract A refractive surgery -1992 -18-(121-124).

-Almallah O.F- capsulorhexis complication with planned extracapsular cataract extraction (letter) - journal of cataract and refractive surgery - 1989 - 15 (232 -233)

-Assia E.L., Apple D.J. Barden A. Tsai J.C, Castaneda V.E., Hoggatt J.S - An Experimental study comparing various anterior capsulectomy techniques - Archives of ophthalmology 1991 109- (642-7)

-Assia E.L. , Apple D.J. Tsai J.C. Lim E.S. - the elastic properties of lens capsule in capsulorhexis - Am. J. Of ophthalmology 1991 - 111 - (628 - 632)

-Apple D.J. Park , S.B. , Merkley, Brems K.H., Richards R.N. , Largley , K.E. Rest, K.L.. and Isenberg. R.A. posterior chamber intraocular lenses in a series of 75 autopsy eyes. Part I. Looplocation. J. Cataract Refractive surgery 12:1986. (358)



- Assia E.L., Apple D.J Tsai J.C and Morgan R.C. mechanism of radial tear formation and extension after anterior capsulectomy .Ophthalmology . 1991, 98:(432- 437)

- Apple D.J. Assia E.L., Wasserman D, et al Evidence in support of the continuous tear anterior capsulectomy capsulorhexis technique ; Trans New Orleans Acta ophthalmol 1990 :(21-47)

- Apple D.J. Mamalis N , Reidy JJ , et al . A comparison of ciliary sulcus and capsular bag fixation of posterior chamber intraocular lenses Am. Intraocular Implant Soc. J. 1985; 11:(4463)

- Budding A. Rosen J - The elastic properties of the lens capsule in capsulorhexis (letter) American Journal of ophthalmology 1991 (474-5)

- Beams RN Apple DJ, Preffer Br, et al - posterior chamber intraocular lenses in a series of 75 autopsy eyes part III : correction of positioning holes and optic edges with the pupillary aperture visual Axis J cataract refract. Surg. 1986; 12: (367-71)

- Blumenthal M Assia and Newman D. The round capsulorhexis capsulotomy and the rationale for 11.0 mm diameter IOL Europe. J Implant Refract surg 1990; 16:(15- 19)

- Brown A.P Nicolas and Sparrow John N.S control of Astigmatism in cataract surg Brit Journal of ophthalmology 198;72:(487-493)

- Ballin N Weis DM : pigment dispersion and intraocular pressure elevation in pseudophakia. Ann. Ophthalmol. 14: 1982 (627- 630)

- Bourne W.M Kaufman H.E. : cataract extraction and corneal endothelium. Am J ophthalmology :1976, 82:(44- 47)
- Bourne W.M Waller R.R , Leisgang T.J Brubker R.F - Corneal trauma in Intracapsular and Extracapsular cataract extraction with lens Implantation Arch of opthamology - 1981-99-(1375-1376)
- Bourne WM Kaufman H.E - endothelial damage associated with Intraocular lenses Am J ophthalmology 1976- 81- (482- 485)
- Corydom L Timm K - continuous circular capsulorhexis and nuclear delivery in planned extracapsular cataract extraction Journal of cataract and refractive surgery 1991-17 - (629- 32)
- Colvard D.M Dunn HA - Intraocular lens centration with continous tear capsulotomy - Jrn. Of cartaract & refractive surgery 1990 - 16 (312- 14)
- Corydon L - Modified forceps for capsulorhexis - Jrn. Of cartaract & refractive surgery 1991- 17(99)
- Campbell D.J : Pigmentary dispersion & glaucoma ; a new theory - Arch opthatol. 97 :1667 - 1672)
- Cheng H, Bates A K et al - A positive corelation of coreal thickness and endothelial cell loss - Arch of opthamol 1988: 106 (920)

- Cory CC prevention and treatment of post implantation astigmatism - J of cataract and refract. Surg. 1989: 15 (58)
- Davidson J.A analysis of capsular bag defects and intracular lens positions for consistent centration I cataract refract- surg. 1986; 12: (124-129)
- Davison J.A - structural features of intraocular lenses designed for use after capsulorhexis  
intraocular lenses J. Of cataract and refract surg. Refract surg 1993; 19: (112- 116)
- Davison J.A- capsule contraction syndrome J. Of cataract and refract. Surg. 1993; 19: (582-589).
- Donders F.C., on anomalies of accommodation and refraction of the eye - L London ; New Sydenham society 1984 : (334)
- Ericson P : effect of IOL position errors on post operative refractive error . J cataract Ref. Surg. 1990 16 : (305-311)
- Elligson F.T. - complications change mark VIII anterior chamber lens implant ( Uvietes , glaucoma , hyphema ) Am. Intraoc. Implant Soc. J 1977: 1991 -3/3 :
- Fisher R.F. : Elastic constants of the human lens capsule J physiol , 1969 1: (201)
- Fisher R.F. and Wakely , J : the elastic constants and ultrastructural organisation of a basement membrane (lens capsule ) . Proc R. soc. Lond. (Biol. ) 1976 : 193 : (335)

- Fisher R.F. : the influence of age on some ocular basement membranes. Eye 1987 : 1: (184)
- Farnsworth Pn, Shyne S.E. Anterior Zonules shifts with age . Exp. Eye res. 1979 : 18: (291-297)
- Fergusson VMG , Spalton D.J : recovery of the BAB after implant surgery test Arch . ophthalmol 1982 : 100 : - (588-590)
- Floyt G. - changes in corneal curvature following cataract extraction - Am. J. Opthal. 1950 :36 (1525)
- Flaharty P.M , Siepser S.B. - surgically induced astigmatism eyes J. Of cataract surg. 1989 : 15 (19)
- Freemann J . - presented at implant section of Am. Academy meeting 1978 .
- Gimble HV , Neuhans . T . - development , adva. And method of continous circular capsulorhexis technique - J. Of cataract and refractive surgery, 1990 - 16 - (31 - 37)
- Gimble HV , Neuhans . T. - continous curvilinear capsulorhexis (letter ) J. Of cataract and refractive Surgery 1991- 17 : (110 - 111)
- Gimble HV - "Eperience with IOL in 33 children convinces the surgeon that the procedure is safe and advantageous" - ocular sug. News : -1987 sept. 1 - (10-11)

- Galand A - A simple method of implantation within the capsular bag - Am. Intraocular Implant Soc. J. , 1983 ; 9: (330 - 332)
- Harris D.J , Spechet CS - Intracapsular lens delivery during Extracapsular lens extraction in association with capsulorhexis - ophthalmology - 1991- 98 - (623 - 7)
- Hunnyar ABL - Avoiding capsulorhexis complications with extra capsular cataract surg. - J of cataract and refractive surg. (letter) 1990 - 16 - (464 )
- Hansen SO Tetz MR , Solomon KD , Borup MD, Brems RN , and Apple DJ , Decentration of flexible loop posterior chamber intraocular lenses in a series of 222 postmyopic eyes . ophthalmology 1988 : 95: (344)
- Hoffer KJ : Pathological examination of a J.- Loop PC IOL in the ciliary sulcus - Am. J. Ophthalmol . 1981 : 92 : (268 - 272)
- Hunter JW : early post operative sterile hypopyon . Brit J. Ophthalmol 1978 : 62: 470 - (473)
- Hansen SO et al : PCO & IOL decentration . part I : Compression of various PCL designs , implanted in rabbit model - J. Cataract ref. Surg. 1988: 14: ( 605-614)
- Jaffe NS. Clayman HM : The pathophysiology of corneal astigmatism cataract extraction . ophthalmology 1975 : 79 (615-30 )



- Johnson AS : Seidl FJ : Postoperative astigmatism induced by intraocular lens tilt . - j. Am. Intraocular implant soc. 1984 ; 10 : (213-4) .

-Jaffe NS , Changing scene of IOL implant surgery - The 31 st annual laectuure - Am. J. Of ophthalmology 1979 : 88: (119 - 128) .

- Jaffe NS , cataract surgery and its complications CV Mos by 1984 : 4th ed : (152-155).

-Jaffe NS, the out look for intraocular lenses through 1990 . J. Cataract refract surg . 1986: 12: (267-272) .

- Johnson Sh. Kratz Rp, Olson Pf : iris transillumination defect & microhyphema syndrome . J. Am. Intraocular implant SOC 1984 : 10 : (425-429 ) .

- Kershsner R. M, - One step forceps for capsulorhexis - Journal of cataract and refractive surgery 1990 16 - (762- 65 ) .

- Kozaki J. , Hindenbu T. Yaruda A, Nagota M - Tilt & decentration of the implanted posterior chamber intraocular lens - Journal of cataract and refractive surgery 1991 - 17 - ( 592-95 ) .

- Krag .S. Thim , K. And Corydon , L.: The stretching capacity of capsulorhexis an experimental study of animal cadaver eyes . Eur. J. Implant refractive surgery . 1990 : 16 : (31 ) .

- Koch D.D. , and Liv J. F. : Zonular encroachment an the anterior capsular Zonular free zone - Am . j . ophthalmol . 1988 :106 : (491)
- Kaufman HE & Katz JI endothelial damage from intraocular lens insertion - invest opthamal 1976 :15: (996)
- Kaufman HE - correctin of apakia XXXVI Edward Jackson Memorial lecture - Am. J of ophthalmology 1980; 89 : (1-10)
- Kratz PR : symposium ; Intraocular lenses complication associated with posterior chamber lenses - ophthalmology :1979: 86 :(659- 661)
- Kartz RP , Mozzocco T.P Davdson BK et al te sheating Introocular lense a report of 1000 cases . Am intraoclar implan soc. J. 1981 , 7 (55)
- Kozaki et al : the tilt and decentration of te implanted PCIOL . the second international implant , Microsurgical and referective keratplasty meeting 1988.
- Kelmann CD : Phaco emulsification and aspiration - A new technique of cataract removal : Am. J. Opthal. 1961; 45 (279)
- Kraff MC , sanders DR , Lieberman HC monitoring for continuing endotheliul cell loss with cataract extractiion and IOL implantation 1982 : 89 (30 - 34)

- Leaming D.V practice style and preferences of ASCRS members 1989 survey , J. Cataract refract surg. 1990 ; 16 : (312 - 314)
  
- Leaming D.V practice style and preferences of ASCRS members 1991 survey , J. Cataract refract surg. 1992 ; 18 : (322 - 324)
  
- Legler UFI , Apple DJ Hund P Kirkconnell WS - Chronic ciliary pain secondary to posterior chamber intraocular lens loop incarceration - Am. J. Ophthalmol 1991 : 111: (513 - 515)
  
- Lee CP capsulorhexis - a 5 years experience Eurj omplant refract surg. 1990, 2: (27- 31)
  
- Legler UF Assia EL Castaneda, Hoggoatt JP , Apple DJ proprospective experimental study of features related to posterior chamber intraocular lens decentration - J cataract Refract surg. 1992: 18 : (449 - 453)
  
- Leite et al : evaluation of quality of cataract surgery II Inflammatory response . Eur. J implant Surg. 1990 : 2: (9 - 14)
  
- Liepman ME pupillary abnormalitis associated with PCL implantation - phtal surg. 1982 : 13 : (197 - 200 )
  
- Lavin M , Jaggger J : Pathogenesis of pupil caputre after PCIOL implantaion Am. J ophthalmol 1986 : 70 (886- 889)
  
- Leite E et al ; evaluation of quality of cataract surgery I corneal endothelial permeablity - Eur. J implant ref surg. 1990: 2: (5-8)

- Maher JF Nucleus expression after capsulorhexis (letter ) J. Of cataract and refractive surgery 1988- 14 - (693)
- Mc Donnell PJ , Champion R, Green WR location and composition of haptics of posterior chamber introcular lenses : histopathologic study of postmortom eyes - Opthamolgy 1987 ; 94 : (136 - 142)
- Masket S (ed) what is your preferred method, configuration , & instrumentation for anterior capsulotomy ? (consultation section ) J cataract Refract. Surg. 1988; 14: (445 - 451)
- Miyake K A sakura M , Kobayash H effect of intraocular lense fixation on the blood aqueous barrier - Am. J. opthalmol 1984 ; 98 : (451-455)
- Moore JC : Intraocular implants, the postoperative astigmatism Br. J. Opthalamol 1980 ; 64 : (318 - 21)
- Mc Donnell PJ , Zaubin MA , Green WR posterior capsule opacification in psuedophkic eyes- opthalmolgy 1983 ; 90 (1548 - 53)
- Miyake K : observing the posterior chamber lens haptic in living postoperative eyes - opthalmic surg. 1984: 15: (8)
- Miyake K , Miyake C : intraoperative posterir chamber lens haptic fixation in human cadver eye - opthalmic surg. 1989: 16: (4) : (230 - 236)

- Mazzocco TR Kratz RP Davidsn B Colvord DM : Secondary posterior chamber intraocular lens implants . J Am. Intraocul Implant Soc. 1987 : 7: (341 - 343)
- Miyake K et al : Florophotmeteric evaluation of blood ocular barries function following cataract surg. & I implantion .J cataract refract surg 1988. 14: (560- 568)
- Meltzer DN sterile hypopyon following IOL surgery - Arch. Ophtalmol 1980 : 98 : (100- 104 )
- Mc Entyre JM: posterior syencha in extra capsular cataract exterior with posterior chamber IOLs. Am. J optharmol 1985 : 17 (664 - 666)
- Matsuda , Manabe - Altration in endotelial cell shapes and pattern after intraoclar surg,. Am. J. Ophthalmol 1986: 98 : (1782- 1784)
- Martin L te effect of posterior vaultuing of IOL on capsular opacification : Eur. J. Of implant and refract. Surg. (2) 1990 :
- Murata T . capsular bag IOL fixation with retention of interior capsule - J . Catarcat and refract. Surg.1985 ; 13 (438 - 441)
- Mishima s . and Hedbeys B O : measurment of corneal thickness with Haag streit pacometer - Arch . ophthal . 1968 : 80 (710)
- Nishi O - Nucleus removal following circular capsularxehis , surface cortex aspiration Journal of cataract and refractive surgery 1990 - 16 (372 - 376 )



- Neuhann , T : Theorie and operavnestichnik der capculaxehis  
Klin Monatsbl Augenhelkd 198 : 190 : (542 )
- Nishi O : Intercapsular cataract surgery with lens epithelial cell  
removal . Part II : effect omn prevention of fibrinuuous reaction  
- J cataract refract surg 1989 : 15 : (301 - 303 )
- Nishi O extracapsular cataract extraction with keyhle  
capsularhexis & lens epithelial cell removal - J cataract refract  
surg 19990 : 16 ; (249 - 252 )
- Nishi O : Incidence of PCO in eyes with & with out PCIOs J  
cataract ref surg . 1986 : 12 : (512 - 522 ) .
- Nishi O : removal of lens epithelial cells by ultra sound in  
endocapsular cataract surg . - ophthal . surg . 1987 : 18 : (577 -  
580 )
- Pande M , continuous corlener ( circular capsulohexis and  
planned extracapsular cataract exraction are they compatible ?  
British Journal of ophthalmology 993 - 77 - (152 - 157 )
- Phillips P . Rosskothess HD , Perez , Emmanuelli J . Koestes C  
. Measurment of intraocular lens decentration & tilt in vivo J  
cataract Refract surg 1988 , 14 ( 129 - 135 )
- Patel J et al : protective effect of the anterior lens capsule during  
ECCE part II : preliminary result of clinical study .  
ophthalmology 1988 : 95 ( 112 - 117 )

- Peter C D : posterior capsule . Do they always tighten ? A for year prospective study-Europ.J. Implants refract surg. 1990:21: (53-55)
- Raper, Hall M J the history of intracular lens. symposium intraocular lens- Trans Am Acad ophthalmol Otolargmgol 1976 : 81 : (67).
- Raper - Hall MJ The control of astig matism after surgery & trauma Br J ophthalmal 1982; 66 : (56-9).
- Raines M F. Coridon P E : posterior synechiae in inter capsular surg. -Ophthal. Surg. 1989 :20 (245).
- Ridlery H: Intraocular acrylic lenses : a recent development in the surgery of cataract - Brit. J ophthalmol 1952: 36: (113-123).
- Ridlery H" Intraocular acrylic lenses" Trans ophthalmol SOC U.K 1951 : 71 : (617).
- Rochels R. Nover A: studies on frequency and causes of decentration of posterior chamber lenses implanted in the capsular bag KLIN. MONASTSBL. AUGENHIELKD. 1988 : 193/6: (585) summary in inglish in excerpta medica 1989 : 43 : (3).
- Rosen E: editional review ; capsular surgery. Eur J implants ref surg vol 1990: 2 : (1-4).

- Rao G.N, Aquavella J V, goldberg S. H, Brik S. L.  
Pseudophakic bullous keratopathy Relationship corneal endothelial status- Ophthalmology 1984-91(1135-1140).
- Shumizu K: Double hook extraction technique -Journal of cataract and refractive surgery 1989- 15- (702-4).
- Shark W. J, and Sherection B: The anterior capsulectomy of extracapsular cataract extraction ophthalmic surg. 1984 15: (911).
- Shumizu K. Double circular capsulotomy and intercapsular phacomulsification Eur J. Implant Refract surgery 1990, 2 : (21-25).
- Sanders DR , Retzlaff JA, Kraft Mc, et al : comparison of SRK / T formula & other theoretical and regression formulas- J cataract refract surgery 1990, 16 : (341-346).
- Shearing, S.P. A practical posterior chamber lens- contact & IOL lens Med. J.1978 : 4 :(114).
- Samders DR et al : break and reestablishment of BAB with implant surgery. Arch ophthalmol 1982 : 100: (588-590).
- Stark WJ. Worthen et al : The F.D.A. report on Intraocular lenses . Am Acadency of ophthalmology 1983 90/4: (311).
- Singh D, kumar K keratometric changes after cataract extraction, Br J ophthalmol 1976 ; 60: (368-41).

- Shearing SP : posterior chamber lens implantation Rager H.C  
Langston "IOL implantation" International ophthalmol  
clinics, 1982: 22 (2) : (135-153).
- Simcoe CW: posterior chamber implantation in extracapsular  
surgery, 'Intraocular' lens - E posen (ED) , C. V: Mosby 1984:  
(403-408).
- Stefni F H-On the pathology of the ciliary sulcus In (ed) :  
pathology of Intracocular lens implantation acta ophthalmol 63  
(suppl 170) 1985: (3-10).
- Streeten BW, pulask JP: posterior zonules & lens extraction  
Arch ophthal . 1978 : 96 : (132-38) .
- Sugar J, IOL insertion- Arch. ophthalmol 1978 : 96 : 449-450.
- Sugar J, Burnett J, Forstot SL: scanning electron microscopy of  
IOL & endothelial cell interaction Am J ophthalmol 1978 : 86 :  
(157-161).
- Solomon K et al : protective effect of the anterior lens capsule  
during ECCE. Part I : experimental animal study ophthalmology  
95; 1985.
- Suagr A, Fetherholf E.C., Lin Luke, obastum S. A, Galin M. A,  
Endothelial cell loss from Intracocular lens Insertion- ophthalmology-  
1978 : 85-(394-399).

- Thim K, Krag S, Corydon L-stretching capacity of the capsulorhexis and nucleus delivery-Journal of cataract and refractive surgery 1991- 17-(27-31).
- Thim K, Krag S, corydon L capsularhexis & nucleus expression Eur. J. implant Refract surg, 1990; 2: 2: (37-41).
- The Miami study group: Cystoid macular edema in aphakic & pseudophakic eyes Am J, ophthalmol. 1979 88 ; (45).
- Thim K, Karg S. corydon L- hydroexpression & Viscoexpression of the nucleus through a continuous circular capsulorhexis J cataract refract surg 1993 ; 19: (209-24).
- Uozato H, Guyton- DL A clinical method for establishing intraocular lens tilt & decentration using 3<sup>rd</sup> 4<sup>th</sup> purkije images. J ophthalmol opt So (JPn 1987; 8: 110-115 ).
- Wasserman D, Apple D.J, Cateneda V. Anterior capsular tears and loop fixation of PCIOL ophthalmology-1991 -98 -(425-31).
- Witteman G.J- Avoiding capsulorhexis complications with extracapsular cataract surgery(Letter ) Journal of cataract and refractive surgery 1989-1 :15- (463-4).
- Wilson DJ, Jaeger MJ, Green WR, Effects of extracapsular cataract extraction on the lens the lens zonules- ophthalmology 1987: 94 : (467-70).